http://jmscr.igmpublication.org/home/ ISSN (e)-2347-176x ISSN (p) 2455-0450 crossref DOI: https://dx.doi.org/10.18535/jmscr/v7i9.03



Journal Of Medical Science And Clinical Research

## **To Study MRI Changes in Severely Anemic Children (0-3 Years)**

Authors Dr Parminder Kaur, Dr Parveen Mittal Government Medical College, Patiala \*Corresponding Author Dr Parminder Kaur

### Abstract

This observational study was done on 25 severely anemic children aged 0-3 years admitted in the emergency department of GMC Patiala. The aim of the study was to study MRI changes in these children. The classification was done according to type of anemia, neurological changes and MRI findings. Cortical atrophy (table 1) was found to be in 15 out of 25 cases of severe anemia which accounted for 60% of the cases. (table 2). 14 cases out of total children with cerebral atrophy had dimorphic anemia accounting for 56% cases. (table 3).

Keywords: severe anemia, cerebral atrophy, neurological finding, dimorphic anemia.

### Introduction

According to NFHS3 79% of Indian children have anemia (71% urban, 84% rural). Prevalence of anemia globally in children 0-3 years group was found to be 47.4%. Anemia is defined as when Hemoglobin concentration is more than 2 SD below the mean for age and sex. According to WHO in 0-3 years cut off Hemoglobin for defining anemia is 11 gm.<sup>[1]</sup>

The Hb level at which sign symptoms of anemia develop depends on the rate of development of anemia. The manifestations vary from irritability, skin. mucosa stomatitis, changes, hyper pigmentation of skin on knuckles, HSM. neurological features. Early neurological features are hypotonia, developmental delay, seizures, loss of position, vibration, sensory deficit, memory loss. The neurological abnormality can develop in absence of hematological abnormality in case of Vit B12 deficiency<sup>[2]</sup>. Infantile tremor syndrome, neuropathy (cerebral atrophy), blindness (optic atrophy) are consequences of Vit B12 deficiency. Vit B12 deficiency in infants is most often nutritional due to low cobalamine levels in breast milk of Vit B12 deficient mother<sup>[3]</sup>.

### **Aims and Objectives**

To study MRI changes in cases of severe anemia in children 0-3 year's age group.

#### **Material and Methods**

This study was done on 25 severely anemic children age group 0-3 years. They were classified according to age, sex, type of anemia, any neurological finding and development abnormality. Further MRI studies were done. All this data was collected and the cases with cerebral atrophy were recorded.

#### **Inclusion Criteria**

• Children 0-3 yrs age with

## JMSCR Vol||07||Issue||09||Page 14-16||September

- Severe Anemia (Pallor)
- Seizures
- Infantile Tremor Syndrome
- Developmental Delay
- Regression of Milestones
- Any Other Neurological Finding

## **Exclusion Criteria**

- More than 3 years old
- Children with neurological findings attributed to cause other than anemia as malformations, metabolic causes.

## Discussion

Out of 25 severely anemic children grouping was done as follows. 11 were male children and 14 were female. According to age they were classified as under

<1 year	12 (no of children)	
1-2 years	10	
2-3 years	3	

Hence maximum anemic children were under 1 year of age. This result was in consistent with study done by Nadia Roumeliotis in their article titled Vitamin B12 deficiency in infants secondary to maternal causes which showed that infant s Vit B12 levels is related to maternal Vit b12 levels via neonatal stores at birth and amount in breast milk.<sup>[3]</sup> Also in study conducted by Honzik T et al in the year 2010 it was concluded that average age of diagnosis of Vit B12 deficiency anemia was 4 months<sup>[4]</sup>.

On clinical examination 18 children had development delay, 17 out of 25 children had infantile tremor syndrome, this is in consistent with the study done by Honzik T et al titled Clinical presentation and metabolic consequences in 40 breast fed infants with nutritional Vit B12 deficiency- what have we learned?. In their study the percentage of babies with varied clinical presentation in Vit B12 deficiency were as follows:<sup>[4]</sup>

Failure to thrive	48	Developmental delay 38
Hypotonia	40	Microcephaly 23

In MRI studies 15 out of 25 cases had cerebral atrophy accounting for 60 % cases. Out of these 15 cases 14 cases had picture of dimorphic anemia on PBF. This result is comparable to the study done by Karl -olof lovblad titled Retardation of myelination due to dietary Vit B12 deficiency: cranial MRI findings. MRI findings in 14 .5 months old baby with psychomotor retardation and strict vegetarian parents revealed severe brain atrophy and retarded mylenation frontal and temporal lobe most affected.<sup>[5]</sup>

Also study done by Chiara Briani titled Cobalamine deficiency: clinical picture and radiological finding revealed that MRI in such children showed loss of white matter and delayed myelination<sup>[6]</sup>. Similarly study done by Nadia Roumeliotis showed that MRI changes in vit B12 deficiency children showed enlargement of lateral and third ventricle, subarachnoid space enlargement consistent with atrophy and microcephaly.<sup>[3]</sup>

1 2		
Present study MRI	Cerebral atrophy	
changes in anemic		
children		
Karl -olof lovblad	severe brain atrophy and	consistent
	retarded mylenation	
	frontal and temporal	
	lobe most affected.	
Chiara Briani	loss of white matter and	consistent
	delayed myelination	
Nadia	subarachnoid space	consistent
	enlargement consistent	
	with atrophy	
	with atrophy	

**Table 1:** MRI Showing Cerebral Atrophy andDilation of Ventricles

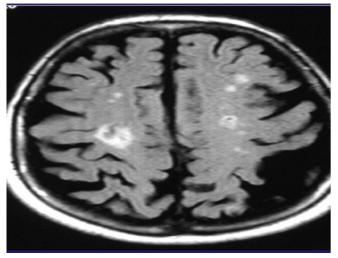

Dr Parminder Kaur et al JMSCR Volume 07 Issue 09 September 2019

# JMSCR Vol||07||Issue||09||Page 14-16||September

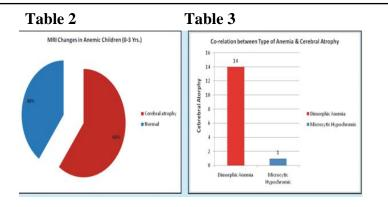

## Conclusion

Cerebral atrophy was found in 60% of severely anemic children. And 56% of total Vit B12 deficient severely anemic children had cerebral atrophy.

## Bibliography

- Tulika Seth. Hematological disorders. In:Ghai Essential Pediatrics. Vinod KP; Arvind Bagga; Aditi Sinha.8<sup>th</sup> edn. 2013;12:330-31.
- Norma B.Lerner. Vitamin B 12( Cobalamine) deficienc. In: Nelson Textbook Of Pediatrics. Kliegman; Stanton; St Geme; Schor. 20<sup>th</sup> edn 2016;454.2:2321.
- Roumeliotis N., MD, Dix D., MB, Lipson A., MD. Vitamin B12 deficiency in infants secondary to maternal causes. CMAJ.2012Oct2;184(14):1593-98
- T Honzik., M Adamovicova., V Smolka., M Magner., E Hruba., J Zeman. Clinical presentation and metabolic consequences in 40 breast fed infants with nutrional vitamin B12 deficiency- what we have learned?. Eur J Pediatr Neurol. 2010 Nov;14(6):488-95.
- Lovbland K., Ramelli G., Remonda L., Nirkko AC., Ozdoba C., Schroth G. Retardation of myelination due to dietary vitamin B12 deficiency: Cranial MRI findings. Pediatr. Radiol.1997;27:155-158.doi:10.1007/s002470050090.[Pub Med][Cross Ref].

 Briani C., Torre DC., Citton V., Manara R., Pompanin S., Binotto G et al. Cobalamine deficiency: Clinical Picture and Radiological Findings. Nutrients. 2013Nov;5(11):4521-39.