http://jmscr.igmpublication.org/home/ ISSN (e)-2347-176x ISSN (p) 2455-0450

crossref DOI: https://dx.doi.org/10.18535/jmscr/v7i7.113



### **Case Report**

### **Triple Testes – A Rare Case**

Authors

Dr Priyanka Gupta<sup>1</sup>, Dr Amit Mainra<sup>2</sup>, Dr Raj Kumar<sup>3</sup>, Dr Digvijay Tanwar<sup>4</sup>

<sup>1</sup>Department of Dermatology, IGMC, Shimla <sup>2</sup>Department of Surgery, IGMC, Shimla <sup>3</sup>Department of Paed., Surgery, IGMC, Shimla <sup>4</sup>Department of Surgery, IGMC, Shimla Indira Gandhi Medical College (IGMC), Shimla (H.P) \*Corresponding Author

### **Dr Amit Mainra**

C/O Sh. Lalit Gupta, Basera, Airport Road, Lower Totu (Near Arya Clinic), Shimla (H.P) -171011

#### **Abstract**

Polyorchidism is a very rare congenital anomaly, less than 200 cases reported in literature. Triorchidism is commoner in polyorchidism, mostly extra testes found in left side. We report a case of two years old patient with incidental finding of third testis during orchidopexy for left palpable undescended testis.

**Keywords:** Undescended, polyorchidism, triorchidism, orchidopexy.

### Introduction

Polyorchidism is an uncommon congenital anomaly that is defined by presence of more than two testes in a man. The supernumerary testes may be present in scrotum or in inguinal canal or even intra-abdominally. It is a very rare congenital disorder, with fewer than 200 cases reported in medical literature.<sup>[1]</sup> Polyorchidism is frequently associated with additional urological pathologies such as undescended testis, inguinal hernia, testicular torsion, hydrocoele, malignancy and infertility.<sup>[2,3]</sup>

### **Case Report**

We report a case of triple testes, an incidental finding during left orchidopexy for left undescended testis. A two years old male child

was brought to the hospital with the complaints of swelling in the left inguinal region. Patient was diagnosed as a case of left palpable undescended testis. On clinical examination, left scrotum was empty with a firm swelling present at left deep inguinal ring of size  $0.5 \times 0.5$  cm and right testis was palpable normally in the right scrotum. After investigations, the patient was posted for left orchidopexy/orchidectomy surgery under spinal anaesthesia. Intra-operatively it was found that the spermatic cord had two vas-deferens. There were two sacs present in the left inguinal canal (Figure-1, 2). First sac was present in mid inguinal area with soft flabby atretic testis which was excised. Second sac was present at deep inguinal ring with soft testis of size  $0.5 \times 0.5$  cm. Sac was opened

## JMSCR Vol||07||Issue||07||Page 640-643||July

and orchidopexy (fixation) was done at the upper half of left scrotum.

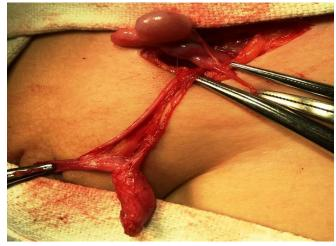

**Figure 1**: Intra-operative view of left inguinal canal showing two testicles.

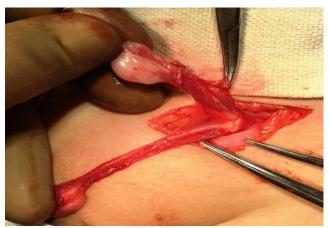

**Figure 2:** Another view of left inguinal canal showing two testicles.

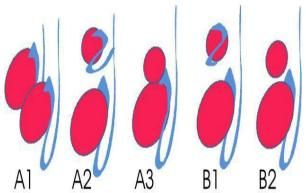

Figure 3-Classification of Polyorchidism.<sup>[9]</sup>

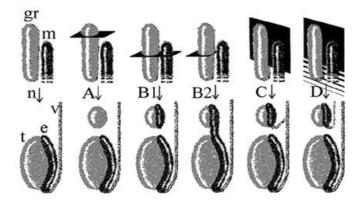

**Figure 4**: In a normal embryo (n), at about 6 weeks of embryonic life, the primordial testis develops from the primitive genital ridge (gr) medial to the mesonephric duct (m). At about 8 weeks of embryonic life, the primordial testis (t) takes shape, and the epididymis (e) and vas deferens (v) arise from the mesonephric (Wolffian) duct. <sup>[8]</sup>

### **Discussion**

Polyorchidism is the occurrence of more than two testes. It is a very rare congenital anomaly of the genital tract.<sup>[4,5]</sup> The condition is usually asymptomatic. A man who has polyorchidism is known as a polyorchid. Though the first histologically proven case was reported by Ahlfeld in 1880, Arbuthnot Lane reported the first case found at surgery in 1895.<sup>[2,6,7]</sup>

**Classification**: Polyorchidism occurs in two primary forms: type A and type B (Figure 3). [1]

- a) Type A: the supernumerary testicle is connected to a vas deferens. These testicles are usually reproductively functional. Type A is further subdivided into:
  - i. Type A1: complete duplication of the testicle, epididymis and vas deferens.
  - ii. Type A2: the supernumerary testicle has its own epididymis and shares a vas deferens.
  - iii. Type A3: the supernumerary testicle shares the epididymis and the vas deferens of the other testicles.
  - b) Type B: the supernumerary testicle is not connected to a vas deferens and is

### JMSCR Vol||07||Issue||07||Page 640-643||July

therefore not reproductively functional. Type b is further subdivided into:

- i. Type B1: the supernumerary testicle has its own epididymis but is not connected to a vas deferens.
- ii. Type B2: the supernumerary testicle consists only of testicular tissue.

On the basis of the embryologic development, Leung classified polyorchidism into four types (Figure 4). In type A, the supernumerary testis lacks an epididymis and vas deferens. It happens when the division separates a small part of the genital not in contact with ridge mesonephric ducts (rete testis). In type B, the supernumerary testis has its own epididymis. Depending on degree of division, the the supernumerary testis may be connected longitudinally to the epididymis of the normal testis and its vas deferens (B2), or it may lack any connections to the normal testis (B1). The division of the genital ridge occurs in the where the primordial gonads are region attached to the mesonephric ducts (rete testis). In type C, the supernumerary testis has its own epididymis and shares the vas deferens with the regular testis in a parallel fashion. variant results from This incomplete longitudinal division of the genital ridge and the proximal portion of the mesonephric duct. In type D, complete longitudinal duplication of the genital ridge and mesonephric duct occurs, with resultant complete duplication of testes, epididymides, and vas deferens. This type may be associated with an ipsilateral duplicated and is the least common. [8] It believed to result embryologically from abnormal division of the genital ridge. [4] Embryological theories responsible for

Embryological theories responsible for polyorchidism include:

- i. degeneration of parts of the mesonephric components;
- ii. Duplication of the genital ridge; or
- iii. Division of the genital ridge.

There is an increased risk of malignancy if supernumerary testicles are detected. [6]

**Differential diagnosis:** Possible differential considerations include scrotal hernia, bilobed testicle, crossed testicular ectopia, testicular tumour. [9]

**Management:** Because polyorchidism is very uncommon, there is no standard treatment for the condition. Prior to advances in ultrasound technology, it was common practice to remove the supernumerary testicle. <sup>[10]</sup> Several cases have been described where routine follow-up examinations conducted over a period of years showed that the supernumerary testicle was stable. <sup>[1]</sup>

# **Source of support-** Nil **Conflict of Interest-** None

#### References

- 1. Bergholz R, Wenke K. "Polyorchidism: A Meta-Analysis". J. Urol. 2009; 182(5): 2422-7.
- 2. O'Sullivan DC, Biyani CS, Heal MR. Polyorchidism: causation and management. Postgrad Med J. 1995; 71:317–8.
- 3. Spranger R, Gunst M, Kuhn M. Polyorchidism: a strange anomaly with unsuspected properties. J. Urol. 2002; 168:198.
- 4. Woodward PJ, Schwab CM, Sesterhenn IA (From the archives of the AFIP: extra testicular scrotal masses: radiologic-pathologic correlation. Radiographics. 2003; 23:215-40.
- 5. Sheah K, Teh HS, Peh OH. Supernumerary testicle in a case of polyorchidism. Ann Acad Med Singapore. 2004;33:368–70.
- 6. Ahlfeld F. Die Missbildungen des Menschen. In: Ahlfeld F, Eds. A Book. Leipzig, Germany: Grunow; 1880:126.
- 7. Lane A. A case of supernumerary testes. Trans Clin Soc Lond. 1895;28:59-60
- 8. John B. Amodio, Majid Maybody, Christya Slowotsky, Karen Fried,

Christopher Foresto, Polyorchidism: Report of 3 Cases and Review of the Literature. J Ultrasound Med. 2004;23:951-7

- Matt AM, Rafailidis V, et al. Polyorchidism. http://radiopaedia.org/articles/polyorc hidism.
- 10. Leung A K. "Polyorchidism". American Fam Physician.1988;38(3):153-6.