2020

http://jmscr.igmpublication.org/home/ ISSN (e)-2347-176x ISSN (p) 2455-0450 crossref DOI: https://dx.doi.org/10.18535/jmscr/v8i12.46



Journal Of Medical Science And Clinical Research

# Acute Lung Injury Following Accidental Exposure to LPG in a Young Adolescent Male

Authors

Sanjay Fotedar<sup>1</sup>, Sudhir Kumar Atri<sup>2</sup>, Homdutt<sup>3\*</sup>, Arun Kumar<sup>4</sup>

<sup>1</sup>Associate Professor, Departmentof Medicine, Pt. B.D. Sharma PGIMS, Rohtak
<sup>2</sup>Senior Professor, Departmentof Medicine, Pt. B.D. Sharma PGIMS, Rohtak
<sup>4</sup>Demonstrator, Department of Forensic Medicine, Pt. B.D. Sharma PGIMS, Rohtak
\*Corresponding Author

Homdutt

Junior Resident, Department of Medicine, Pt. B.D. Sharma PGIMS, Rohtak, Haryana - 124001, India

## Abstract

Liquefied Petroleum Gas (LPG) a common domestic and commercial fuel and being in worldwide uses, poses potential toxic health hazards. Toxicity due to LPG exposure varies between the clinical spectrum of mild symptoms to life threatening event in form of cardiac, respiratory and neurological complications as reported in literature. We presenting a case of young adolescent with accidental exposure to LPG presented as acute lung injury.

Keywords: Liquefied Petroleum Gas(LPG), acute lung injury.

### Introduction

LPG a mixture of aliphatic hydrocarbon gases used as domestic fuel and in vehicles, available in pressurizedcylinders. Primarily constituted by butane (80%) and propane (20%) which are inflammable gases and propylenes and butylenes added in small concentrations. As precautionary measure mercaptans are added as it has malodorous smell to detect any leakage. Various case reports with different clinical manifestations have been reported in literature<sup>1,2</sup>. In present case report authors describing a case of an accidental inhalation of LPG associated with acute lung injury in adolescent male.

### **Case Report**

A 18 year old young adolescent male presented with shortness of breath developed while entering

bathroom for taking bath with history of exposure to LPG due leakage in the heating system left partially open. Patient complained of difficulty in breathing, dry cough and palpitations. Patient denied any previous history of fever, cough with expectoration, altered sensorium, seizures or drug intake.

On presentation patient was conscious able to walk with support. Examination revealed PR 120/min, BP -110/70 mmHg, RR- 28/min with normal body temperature. There was no pallor, icterus, cyanosis, peripheral edema. Systemic examination revealed fine crepitations on auscultation of chest, tachycardia on cardiac examination, rest was normal. Investigations showing TLC-8000 cells/µL, N54, L40, M2, E4, B0, LFT and RFT were within normal limits.ABG analysis showed PaO2 80% on room air, PCO2

# JMSCR Vol||08||Issue||12||Page 267-269||December

2020

38, PH-7.38, Spo2 86%. Chest roentgenogram PA view revealed B/L non homogenous opacities predominantly in mid and lower zones, ECG showed sinus tachycardia with generalized ST segment changes.

Patient was managed with Oxygen therapy via venturimask @ 8-10L/min, propped up position,

Nebulization with bronchodilators and IV Antibiotics. Patient started maintaining O2 saturation on room air after 48 hours and ECG changes also settled after same time period. Patient was discharged on 4<sup>th</sup>day.

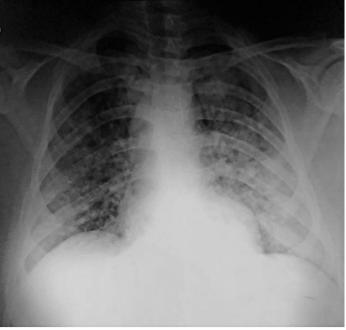

Figure-1-X-Ray chest PA view showing haziness in B/L mid and lower zones

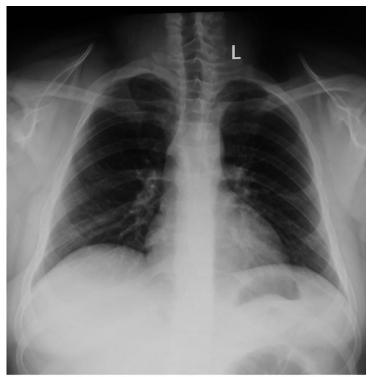

Figure-2: X-ray chest PA view after 48hrs showing B/L clear lung fields

# JMSCR Vol||08||Issue||12||Page 267-269||December

2020

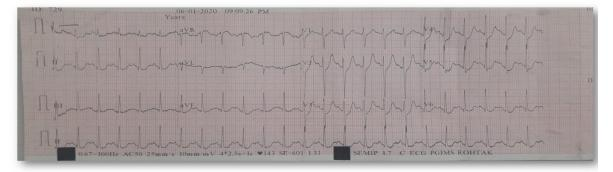

Figure-3: ECG - At presentation: Sinus tachycardia with generalized ST-T changes

#### Discussion

The initial exposure to LPG inhalation is associated with local irritation of nose, pharynx and eyes. Prolonged exposure leads to dizziness, headache and progressive shortness of breath, altered sensorium and cardio respiratory arrest. The documented causes of hypoxia has been substances released on incomplete combustion of LPG mainly carbon monoxide, Sulphur dioxide, Nitrous oxide and suspended particulate matter. Pulmonary edema and advanced circulatory failure has been demonstrated on autopsy with biochemical analysis revealing myocardial ischemia and hypoxia. Rhabdomyolysis with renal failure has also been reported<sup>1</sup>. Giddiness, headache, severe ataxia and reduced level of consciousness secondary to neurotoxic effects of gases released on incomplete combustion of LPG especially mercaptans. These hydrocarbons being lipophilic enter into circulation after inhalation and are responsible for CNS manifestations. Oxidant effects associated with methyl mercaptane can cause hemolysis particularly in G6PD deficient patients. Most of the cases reported previously were associated with history of inadequate ventilation and combustion of LPG but in our case there was exposure of LPG leakage<sup>1,2</sup>.

There are reports in literature that pure form of LPG is associated with various complications, CNS effects, Arrhythmias and Rhabdomyolysis has been reported<sup>4</sup>. Despite having low toxic potential the constituent gases of LPG- propane, butane and mercaptane can cause damage due to oxidant and direct toxic effects as in our case

acute lung injury and arrhythmia was the main presentation. Cardiovascular mortality associated with butane is due to enhanced sensitization of myocardium to effects of catecholamines predisposing to life threatening arrhythmia including Ventricular Tachycardia. Hydrocarbons can cause inflammation, pneumonitis and edema in lungs<sup>1,4</sup>.

#### References

- Prasad S, Singh R, Manocha R, et al. Acute massive rhabdomyolysis due to inhalation of LPG. Journal of the Association of the Physicians of India 2009;57:472-3
- Jafar N, Simin H, Mortaza S. A Case Report: Convulsion and Reduced Level of Consciousness in Two Children Following Liquefied Petroleum Gas Inhalation. J Environ Anal Toxicol 2017; 7(2): 444.
- Sen, A., &Erdivanli, B. (2015). Cardiac arrest following butane inhalation. Anesthesia, essays and researches;9(2): 273–5.
- Sugie H, Sasaki C, Hashimoto C, Takeshita H, Nagai T, Nakamura S, Furukawa M, Nishikawa T, Kurihara K. Three cases of sudden death due to butane or propane gas inhalation: analysis of tissues for gas components. Forensic Sci Int. 2004 Jul 16; 143(2-3):211-4.