www.jmscr.igmpublication.org Index Copernicus Value: 79.54

ISSN (e)-2347-176x ISSN (p) 2455-0450

crossref DOI: https://dx.doi.org/10.18535/jmscr/v7i6.07



Research Article

A Retrospective Study of Histopathology of Psoriasis Vulgaris in a Tertiary Hospital

Authors

Renuka Satish Ashtekar¹, Anup Phadke², Pramila Patil³, Yogesh M Shah⁴

¹Professor & HOD, Department of Dermatology, Venereology & Leprosy ²Senior Resident, Department of Dermatology, Venereology & Leprosy ³Ex-Professor, Department of Pathology

⁴Ex- Professor, Department of Dermatology, Venereology & Leprosy In Bharati Vdyapeeth (Deemed to be University) Medical College & Hospital, Sangli, India Corresponding Author

Renuka Satish Ashtekar

Professor & HOD, Department of Dermatology, Venereology & Leprosy In Bharati Vdyapeeth (Deemed to be University) Medical College & Hospital, Sangli, India

Abstract

Introduction: Psoriasis affects about 1.5-3% of world's population. There are other papulosquamous dermatoses mimicking psoriasis morphologically which can be differentiated histopathologically. The histologic changes in psoriasis vulgaris (plaque psoriasis) vary considerably depending on the stage of the lesion.

Aims and Objectives: This study was done to evaluate the occurrence of Munro micro-abscess and the spongiform pustule of Kogoj in psoriasis vulgaris and to evaluate various histologic changes in psoriasis vulgaris.

Materials & Methods: A retrospective, cross sectional study done in Dept of Pathology & Dept. of DVL, for a period of 6 months, in which Histopathology slides and Clinical notes in the records of patients with diagnosis of Psoriasis from Jan 2012 to Dec 2016.

Statistical analysis: Percentages

Results: A total of 44 diagnosed cases of psoriasis were studied, male to female ratio was 1.09: 1 and maximum patients were in 3rd & 4th decade. Out of 44 cases, 40 (90.90%) cases had erythematous scaly plaques f/b hyperpigmented plaques in 4 (9.10%) and limbs was commonest site of involvement f/b trunk, scalp & face. Histopathological findings of Acanthosis, Parakeratosis, Suprapapillary thining, Hypogranulosis & Dilated capillaries were seen in maximum cases. Munro's micro abscesses & Spongiform pustule of Kogoj were seen in 38 (86.36%) & 10 (22.72%) respectively.

Conclusion: Psoriasis has varied clinical presentations. So, biopsy of a lesion at different stages of presentation in same patient will differ. Presence of Munro's microabscess & Spongiform Pustule of Kogoj is seen in early lesion of psoriasis, these may not be seen in long – standing lesions. Other histological features alongwith clinical correlation may help in diagnosis of psoriasis even in absence of Munro's microabscess & Spongiform pustule. So, histopathology serves as a diagnostic tool and rules out other lesions that mimic psoriasis.

Keywords: Psoriasis, Munro's microabscesses, Spongiform Pustule of Kogoj.

JMSCR Vol||07||Issue||06||Page 33-38||June

Introduction

Psoriasis (Greek. Psora, the itch)¹ is a common, chronic, relapsing, papulosquamous dermatitis, characterized by an epidermis covered by silvery scales.² Papulosquamous dermatitis comprises a of dermatoses that have distinct group morphologic features. Psoriasis affects about 1.5population.^{4.5} 3% world's papulosquamous dermatoses mimicking psoriasis morphologically are Pityriasis rosea, Lichen planus, Seborrheic dermatitis, Pityriasis rubra pilaris, Parapsoriasis, Drug eruptions, Tinea corporis, and Secondary syphilis.³ The typical histological changes seen in Psoriasis are regular acanthosis, papillomatosis, thinning suprapapillary plates of epidermis, diminished or absent granular layer, confluent parakeratoses, munro microabscess and the spongiform pustule of Kogoj, 4,5 and dilated & tortuous capillaries with perivascular lymphocytic infiltrate. Munro's microabscesses are collections of neutrophils and pyknotic nuclei of neutrophils in mounds of parakeratoses.^{5,7} It is observed only in early scaling papule and near the margin of the advancing plaques.⁵ Sometimes it may not be seen because of the sampling error. The Spongiform pustule of Kogoj is a micropustule of neutrophils in a sponge-like network formed by degenerated and thinned epidermal cells.⁵ It is considered to be truly diagnostic and specific for psoriasis however is not always seen in long-standing lesions.^{5,6}

Aims and Objectives

To evaluate the occurence of Munro's micro abscess and the Spongiform pustule of Kogoj in psoriasis vulgaris and various histologic changes in psoriasis vulgaris. To study the usefulness of histologic features like Munro's microabscess and the Spongiform pustule of Kogoj in the diagnosis of psoriasis and to explore the alternative histologic features for the diagnosis of psoriasis vulgaris.

Materials and Methods

A Retrospective, cross sectional study was conducted in Department of Pathology & Department of Dermatology, Venereology & Leprosy (DVL) at Bharati Vidyapeeth (Deemed to be University) Medical College & Hospital, Sangli from January 2012 to 2016 for a period of 6 months, in which Histopathology slides and Clinical notes in the records of patients with diagnosis of psoriasis were enrolled, studied and analyzed. There were no exclusion criteria's. All the histology slides were reviewed to confirm the diagnosis and clinical study histopathological and clinical features in psoriasis vulgaris. The findings were tabulated. Statistical analysis was done with percentages. The study was carried out after approval from Institutional Ethical Committee.

Observations and Results

Total 44 diagnosed cases of psoriasis were studied from January 2012 to December 2016, out of which total males were 23 (52.27%) and females were 21 (47.73%). The male to female ratio been 1.09: 1. The maximum patients were in 3rd & 4th decade. Clinically 40 (90.90%) patients had erythematous scaly plaques (Fig 1,2) followed by hyperpigmented plaques (Fig 3) in 4 (9.10%). Limbs was commonest site of involvement followed by trunk, scalp (Fig 4), palms (Fig 5), soles & face. Itching was present in 32 cases (72.72%), Auspitz's sign 15 cases (34.09%) & Koebner's phenomenon in 6 (13.63%).

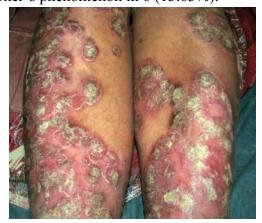

Fig 1: Well defined erythematous scaly plaques on both lower extremities.

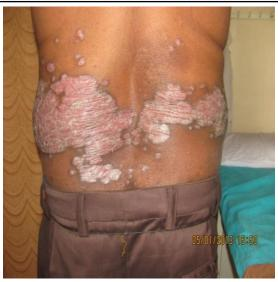

Fig 2: Well defined erythematous scaly plaques on lower back.

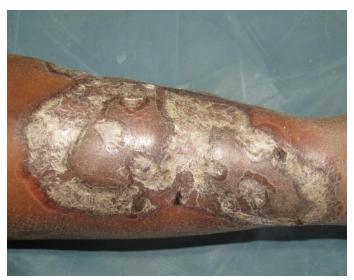

Fig 3: Hyperpigmented scaly plaque on lower leg

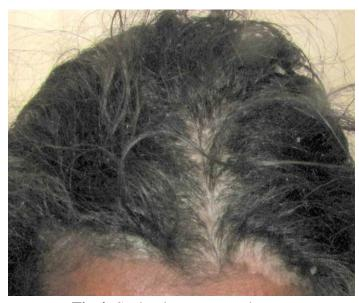

Fig 4: Scaly plaques on scalp.

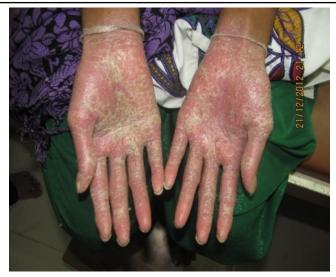

Fig 5: Scaly plaques on palms.

Table 1: Histopathological findings of psoriasis of skin

Histological features	Number of cases (n =44)	Percentages %
Acanthosis	42	95.45
Hyperkeratosis	18	40.90
Parakeratosis	41	93.18
Munro's	38	86.36
Microabscesses		
Elongated Rete Ridges	38	86.36
Suprapapillary Thining	40	90.90
Hypogranulosis	40	90.90
Spongiosis	18	40.90
Spongiform Pustule of	10	22.72
Kogoj		
Dilated Capillaries	42	95.45
Lymphocytic Infiltrate	40	90.90
Mononuclear cell infiltrate	4	9.09

Table 1 shows that the above histopathological findings seen in slides of 44 patients.

histopathological findings The seen were Acanthosis (95.45%), Hyperkeratosis (18%), Parakeratosis (41%), Munro's micro abscesses (86.36%), Elongated rete ridges (86.36%), Suprapapillary thining (90.90%), Hypogranulosis Spongiosis (40.90%), Spongiform (90.90%),pustule of Kogoj (22.72%), Dilated capillaries (95.45%), Lymphocytic infiltrate (90.90%) and (9.09%). Mononuclear infiltrate The histopathological findings of Acanthosis, Parakeratosis, Suprapapillary thining, Hypogranulosis & Dilated capillaries were seen in maximum cases. Munro's micro abscesses &

JMSCR Vol||07||Issue||06||Page 33-38||June

Spongiform pustule of Kogoj were seen in 38 (86.36%) & 10 (22.72%) respectively. (Fig 6 to 9).

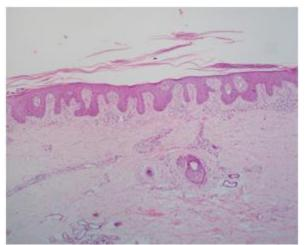

Fig 6: shows hyperkeratosis, suprapapilary thining, elongated rete ridges and dilated capillaries in papillary dermis.

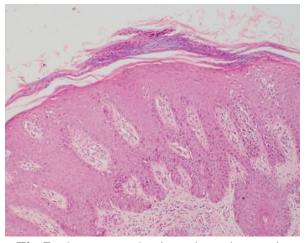

Fig 7: shows acanthosis and parakeratosis

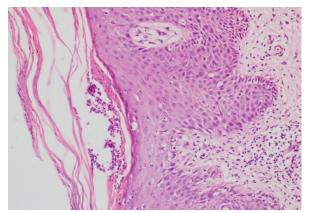

Fig 8: shows parakeratosis and Munro's micro abscesses

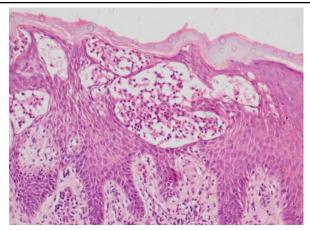

Fig 9: shows Spongiform pustule of Kogoj

Discussion

Psoriasis has many different clinical variants and can resemble other skin diseases such as syphilis. secondary dyshidrotic eczema. dermatitis, pityriasis seborrheic rosea. psoriasiform drug rash, and parapsoriasis.³ Besides, the same patient can present at different times with a different clinical presentation or variant.³ The recurrent nature and prognosis of psoriasis differs, so further highlighting the importance of reaching the correct diagnosis.³ Typical histologic picture of Psoriasis is not always found even if biopsy is taken from a clinically typical lesion.9 The diagnosis of psoriasis in a classical case, can be made on clinical grounds and histopathology is only supportive.⁶

Table 2 shows Present study's histopathological features in comparison to other studies

Histoplogical features	Gordon and Johnson ¹¹ (n = 100)	Pandit GA ¹² (n = 42)	Present study (n = 44)
Acanthosis	100	41	42
Hyperkeratosis	28	10	18
Parakeratosis	97	42	41
Munro's Microabscesses	75	35	38
Elongated Rete Ridges	-	36	38
Suprapapillary Thining	98	40	40
Hypogranulosis	75	39	40
Spongiosis	84	40	38
Spongiform Pustule of Kogoj	31	5	10
Dilated Capillaries	96	41	42
Lymphocytic Infiltrate	95	42	40
Mononuclear cell infiltrate	-	-	4

JMSCR Vol||07||Issue||06||Page 33-38||June

The present study was comparable with studies done by Gordan & Jonnson et al¹¹ and Pandit GA et al.¹² The histopathological findings of acanthosis, pararkeratosis, suprapapillary thining, dilated capillaries and lymphocytic infiltrated around the capillaries were seenin all 3 studies in maximum cases. The finding of Munro's microabscesses in Pandit GA et al was almost same as in present study, also finding of Spongiform pustule of Kogoj was in comparison to other studies.

The histopatholgical findings vary in every patient of psoriasis as it depends on the type of lesion which is taken for biopsy, duration of psoriasis since when the patient is having.

Table 3 shows Clinical Features In Comparison to Other Study

Clinical Features	Pandit GA ¹¹ (n=42)	Present Study (n=44)
No. of males	24	23
No. of females	18	21
Age group	20-40 years	20-40 years
presentation		
Scaly plaques	39	40
Limbs	35	41
Trunk	20	34
Scalp	17	16
Face	10	13
Itching	35	32
Auspitz's sign	27	15
Koebner's	5	6
Phenomenon		

Table 3 shows commonest age group presentation is between 20 to 40 years in present study and study done by Pandit GA et al¹¹. The maximum patients had scaly plaques, the commonest site involved were limbs followed by trunk, scalp & face on the which are comparable in both studies. Itching was present in both studies. Auspitz's sign and Koebners's phenomenon was seen in comparable cases in both studies.

Conclusion

In present study it was concluded that Psoriasis has varied clinical presentations. Besides, the same patient may present with different types of lesions of psoriasis. So, biopsy of a lesion at different stages of presentation in same patient will differ. Presence of Munro's microabscess &

Spongiform Pustule of Kogoj is seen in early lesion of psoriasis, these may not be seen in long – standing lesion. Other histological features like Acanthosis, Hyperkeratosis, Suprapapillary Dilated capillaries, Perivascular thining, lymphocytic infiltrate along with clinical correlation may help in diagnosis of psoriasis even absence of Munro's microabscess Spongiform pustule. So, histopathology serves as a diagnostic tool and rules out other lesions that mimic psoriasis. The most accurate diagnosis is the one that most closely correlates with clinical outcome and helps to direct the most appropriate clinical intervention.

References

- 1. Fry L. Psoriasis. Br J Dermatol 1988;119:445-61.
- 2. De Rosa G, Mignogna C. The histopathology of psoriasis. Reumatismo 2007;59 Suppl 1:46-.
- 3. Mehta S, Singal A, Singh N, Bhattacharya SN. A study of clinicohistopathological correlation in patients of psoriasis and psoriasiform dermatitis. Indian J Dermatol Venereol Leprol 2009;75:100. [PUBMED] _
- 4. Krueger GG, Duvic M. Epidemiology of psoriasis: Clinical issues. J Invest Dermatol 1994;102:14S-8.
- 5. Mobini N, Toussaint S, Kamino H, Noninfectious erythematous, papular and squamous diseases In: Elder DE (Ed in Chief) Lever's Histopathology of the Skin. 9th ed Lippincott Williams & Wilkins, Philadelphia 2005:pp185-186.
- Grover C. Psoriasis. In: Sacchidananand S (Chief Ed). IADVL Textbook of Dermatology 4rded Bhalani Publishing House, Mumbai, India 2015: pp1044-1045.
- 7. James WD, Berger TG, Elston DM. Andrews' Diseases of the Skin Clinical Dermatology 11th ed. Saunders Elsevier, Publication, US 2011:pp.194

- 8. Rupec M. Zur ultrastruktur der spongiformen pustel. Arch Kli Exp Dermatol 1979; 239:30.
- 9. Cox AH, Watson W. Histologic variations in lesions of psoriasis. Arch Dermatol1972; 106:503.
- Abel EA. Papulosquamous disorders. In: Dale DC, Federman DD, editors. Dermatology. Sec. II. Ontario: ACP (American College of Physicians) Medicine Principles and Practice; 2007. p. 1-9.
- 11. Gordon M, Johnson WC. Histopathology and histochemistry of psoriasis. I. The active lesion and clinically normal skin. Arch Dermatol 1967;95:402-7.
- 12. Pandit GA, Narayankar SL. Significance of clinicopathological correlation in psoriasis. Med J DY Patil Univ [serial online] 2015 [cited 2017 Sep 5];8:481-5. Available

from: http://www.mjdrdypu.org/text.asp?2 015/8/4/481/160789.