2019

www.jmscr.igmpublication.org Index Copernicus Value: 79.54 ISSN (e)-2347-176x ISSN (p) 2455-0450 crossrefDOI: https://dx.doi.org/10.18535/jmscr/v7i2.74

Jo IGM Publication

Journal Of Medical Science And Clinical Research An Official Publication Of IGM Publication

## A Study on Rheumatic Fever

Author

Dr Rahmat Ali

Fellowship in Spine Surgery, Senior Consultant Orthopedic Surgeon, Combined District Hospital, Sant Kabir Nagar, UP.

### Abstract

This paper briefly describes about the RHEUMATIC FEVER. It is apparent that there are two particular sorts of reaction with respect to the body to the infectious operator of rheumatic fever; through, proliferative and exudative. The perivascular proliferative kind of sore, taking after an irresistible granuloma, clarifies the subacute and constant character of the clinical indications in numerous patients with this illness. The complex clinical indications of rheumatic fever have been the reason for much perplexity in our origination of the basic idea of the ailment. Another purpose behind this perplexity is the way that such a large number of maladies now and again have joint agonies as a piece of their side effect complex.

#### Introduction

In fact, Wiesel<sup>(1)</sup> has as of late expressed that no under 80 distinctive obsessive conditions have been incorporated under the term stiffness. Bit by bit, as more correct information of different infections has been obtained, in a steady progression of these various conditions has been put in its appropriate nosological position; and we presently understand that aggravation of the joints or muscles is normally a manifestation of some broad ailment. Truth be told, most particular bacterial contaminations may once in a while have joint pain as one of their inconveniences. Be that as it may, the ailment referred to today as rheumatic fever was for the most part respected, until ongoing years, as having joint pain as its primary appearance. Undoubtedly, the term intense articular ailment is adequately graphic to show that generally, at any rate, consideration was

centered around the organs of headway. With the development of auscultatory techniques and the utilization of measurable investigations it ended up obvious a century prior that constant heart valvular ailment was every now and again gone inflammation $^{(2-6)}$ . by intense joint before Endocarditis was then viewed as an entanglement or sequela of intense articular ailment; however we presently understand that heart contribution is the most imperative piece of the illness, and that the patient is regularly experiencing dynamic instinctive disease with almost no proof of joint pain. This adjusted origination of the sickness is reflected in changes in the names connected to it every once in a while; by means of, intense articular ailment, or intense provocative ailment, intense rheumatic fever, or even better, rheumatic fever; the last designation is most likely best in light of the fact that the infection 'not rarely goes

2019

into a subacute or perpetual frame. It is astounding that regardless of the colossal development in they learning of the causation of most regular irresistible sicknesses regardless we should perceive our vulnerability of the etiologic operator this contamination. Certain contributing in ecological variables have been  $proposed^{(7,8)}$ , and non-hemolytic streptococci have been asserted by creators<sup>(9-13)</sup> few to be the causative а microorganisms; yet the disappointment to recuperate these streptococci from a lion's share of patients<sup>(14)</sup> and the reality that the traditional ailment exhibited by man has not been reproduced by immunizing them into the lower creatures<sup>(15, 16)</sup> have caused most understudies to falter before considering the inquiry settled. To get a superior comprehension of rheumatic fever we are, therefore, constrained back to a proceeded with bedside investigation of the patient, with fresher instrumental strategies to help our faculties, and to an examination of the different tissues that can be gotten from the subject amid life and after death. By the connection of the diverse certainties so acquired we ought to touch base at a more correct learning of the life history of the infection. The gross clinical appearances of rheumatic joint inflammation are torment, delicacy, swelling, redness, and nearby warmth diffusely dispersed about the joint; an examination of the synovial liquid uncovers numerous exudative cells, for the most part polymorphonuclear leucocytes. Striking highlights of the intense joint pain are (1) the inclination for the aggravation to migrate~to bounce starting with one joint then onto the next with no evident inclusion of the interceding tissues; (2) the disappointment of the procedure to go ahead to suppuration; and (3) the fast vanishing of the symptoms and indications of aggravation after the patient has taken such antipyretic medications as specific subordinates of salicylic corrosive or phenylcinchoninic corrosive.

### **Histopatkology of Cardiac Lesions**

In fatal cases, the longest recognized<sup>(17)</sup> and most striking gross feature found post mortem is the

appearance of rows of small bead-like excrescences along the free margins of the heart valves. On microscopic examination these verrucae are seen to be made up of coagulated elements derived from the circulating blood, in other words, small globular thrombi deposited on the valvular endocardium at a place where the lining endothelium has disappeared<sup>(18)</sup>. In older verrucae there is also definite evidence of a tendency to healing<sup>(19)</sup>; the vertucae are covered with endothelium and invaded by organizing connective tissues. But even in the young lesions there is seen in the substance of the heart valve under the endocardium distinct evidence of inflammation not exudative but proliferative in nature (Figs. 1 and 2). It is a moot point whether the destruction of the endothelium is primary or subsequent to an injury to the underlying tissue. this, however, are certain-Twat Of we characteristic lesions occur in the mural subendocardial region without primary injury to the endothelium and, also, are found in the base of the valve leaflets (Figs. 3 and 4). It is not difficult to conceive, therefore, of the primary injury of the valves occurring in their substance rather than on their surface; and if this is true it would be better to consider rheumatic disease of these structures as a valvulitis rather than a simple endocarditis. If edema and swelling are present in the valves to the same extent as about the joints, it is easy to think of them as being functionally faulty and to see the possibility of the swollen covering endothelium being broken by repeated impacts against an opposing valve leaflet.

## 2019



When the pericardium is extensively inflamed there is often a wide-spread pouring out of serofibrinous exudate with a plastering together of the two layers of the pericardial sac. Upon first glance this seems an entirely different process than is found in other tissues; but the presence in the pericardium of focal lesions similar to Aschofi bodies, which shortly will be described, indicates that the essential or primary pathological process is similar to that found elsewhere, but that the gross appearance is altered by the peculiar anatomical structure of the pericardial sac, and the manner in which such large endothelial membranes respond to injury. The most generally Specific histological lesion recognized of rheumatic fever is the so called Aschofl body<sup>(20,</sup>

<sup>21)</sup>, which is a sub-miliary nodule located in the myocardium usually in close relationship with small blood vessels (Figs. 6 and 7.). There is practically always a small central area of necrosis surrounded by peCuliar cells, having Clawson (Clawson, B. J., Arch. Int. Med, 1924, xxxiii, 157) directs attention especially to the proliferative nature of the inflammatory process in the valves in 9 cases of rheumatic endocarditis recently studied by him. vesicular nuclei and a cytoplasm that takes a granular red color when stained with methyl green pyronine; usually many cells are present with multiple nuclei, forming a particular type of giant cell, different from that seen in tuberculosis. Mixed with these Aschofi body cells polymorphonuclear leucocytes and are lymphocytes in various amounts, proportional to the acuteness of the general infection. Although the submiliary nodule is primarily in the interstitial tissue, the surrounding muscle fibers are often seen to be involved (Fig. 7). Indeed, certain pathologists claim that the giant cells arise from the muscle fibers, although the majority of observers think that the cells forming the nodules are derived from the endothelium of the perivascular spaces and from the endothelial lining of the blood vessels. Changes in the blood vessels are common; not infrequently one encounters partial or complete closing of the lumina with thrombi that have probably been formed as a result of injury to the vessel wall (Fig. 5). The blood vessel may also be constricted in other ways: We have seen Aschoff bodies in the perivascular space compress one segment of the wall against another (Fig. 6). When two or more submiliary nodules are close together but on different sides of a vessel the edema, often present in the region of such foci, probably forms a constricting ring (Fig.7). Endarteritis, with swelling and proliferation of the endothelium as well as of the other intimal cells, is not infrequently encountered in the smaller branches of the coronary arteries (Fig. 8). Interference with the circulation must lead immediately to disturbed nutrition of the muscle tissue and of the impulse-

## 2019

conducting fibers supplied by the involved blood vessels<sup>(22)</sup>. Bedside study and electrocardiographic investigation in a series of our patients indicates that the myocardium or conduction system was disturbed in about 95 per cent of the cases<sup>(23)</sup>. While it is conceivable that these functional disturbances may have been merely toxic in origin, it seems more rational to conclude that there is a direct relationship between the histopathological lesions demonstrable post mortem, and the disturbed myocardial function found during life. The transitory nature of many of these cardiac disturbances is no argument against their being due to actual focal lesions, for evidence is constantly increasing that focal lesions persist about inflamed joints, even though clinical manifestations of arthritis are present only a few days. It is important, on the other hand, to realize that active disease of the heart may be the only demonstrable evidence of a continuing rheumatic fever infection. Recently, two fatal cases have been brought to our attention in which myocardial weakness was the sole clinical picture, and postmortem the only distinct lesions were Aschofi bodies widely disseminated throughout the heart muscle. In several patients suffering from chronic cardiac disease we have observed relapse after relapse with pyrexia and the general features of recurring infection in which all of the symptoms and signs were referable to myocardial and endocardial involvement. Post mortem, these widespread cases have shown rheumatic myocarditis, along with endocarditis and These pericarditis. correlated clinical. physiological, and pathological studies are giving us a clear conception of the chronic or relapsing nature of rheumatic fever.



### Histopatkology of Subcutaneous Nodules

For many years English clinicians<sup>(24)</sup> have called attention to the frequent occurrence of fibroid nodules in the subcutaneous tissue of rheumatic children. Anatomically, they are found in the deep fascia over bony prominences and in tendon sheaths and tendons. The essential histological picture is similar to that seen in the Aschoff body<sup>(25)</sup>. In close apposition to areas of cellular proliferation there is tissue destruction varying in size from small submiliary areas to long strands of hyaline necrosis affecting connective tissue fibers; combined with necrosis are deposits of fibrin (Fig. 9). Surrounding these destroyed foci are found numerous cells similar in appearance and staining reaction to the type of cells found in Aschoff bodies; multi- nuclear giant cells are also present (Figs. 10 and 13). In nodules it is not difficult to demonstrate these endothelioid cells arising from perivascular spaces as well as from the vascular endothelium (Figs.11 and 12). In fact, the participation of the blood vessels in the general response is one of the most marked features of the subcutaneous nodules. Many capillaries are seen in which the swollen endothelium has practically obliterated the lumen; in the arterioles the proliferation of the endothelium at times takes the form of a crescent-shaped mass of cells, appreciably narrowing the vessel. Still other small arteries are seen obliterated by thrombi; in others the media is involved; and surrounding many of the smaller vessels there can often be seen collections of endothelioid cells evidently compressing the walls. A participation of fibroblasts arising from the connective tissue is easy to demonstrate. A few polymorphonuclear cells and lymphocytes invade the diseased tissue and foci of edema are demonstrable. While, grossly, these nodules vary in size from 0.5 to 5 or 10 mm. it is evident upon microscopic examination that the larger nodules are composed of a conglomeration of submiliary nodules (Fig. 9). The pathological unity of the myocardial and subcutaneous lesions is. therefore. easily comprehensible.

Dr Rahmat Ali JMSCR Volume 07 Issue 02 February 2019

## 2019

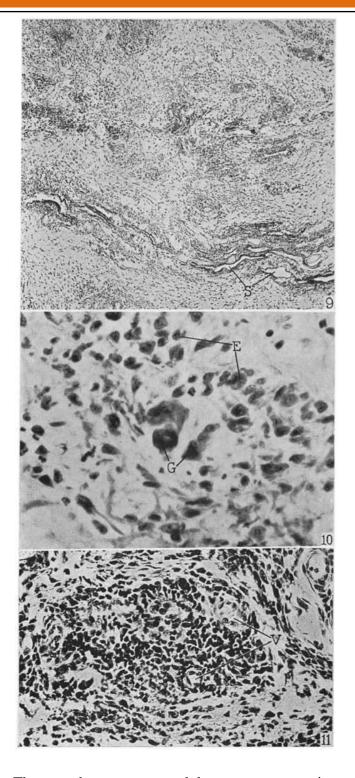

These subcutaneous nodules attract attention clinically only on account of their mechanical presence. They are usually painless because they are not in close apposition to nerves. Involving only connective tissue which has no important function except that of a supporting structure, they are not a local source of danger. Their chief significance is that they indicate a similar process going on in such important organs as the heart or brain.

### **Histopathology of Joint Lesions**

The inflammation of the joints, a most outstanding feature from the patient's viewpoint, has been the least studied by histopathological methods. The transient nature of the arthritis, and the fact that patients rarely succumb to the acute disease easily explains the apparent gap in our knowledge. Heart failure is practically always accountable for the death of these patients at a time when the arthritis has disappeared, and hence the chief attention of the pathologist has been directed to this organ.

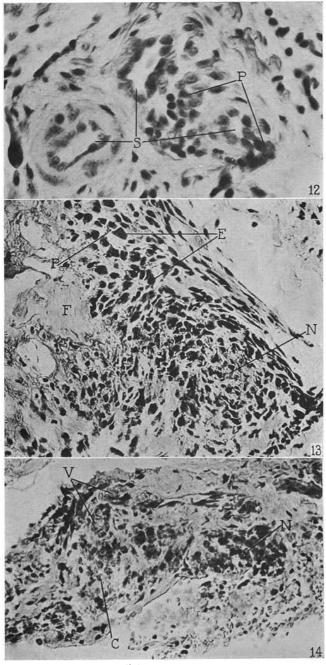

Nevertheless, Fahr<sup>(26)</sup> has found changes in the capsule of the knee of patients succumbing to

2019

rheumatic fever which he states are in every way comparable to the myocardial lesions. Coombs<sup>(27)</sup> makes a similar statement concerning the shoulder joint of one patient. Lately, we have examined portions of the capsule of the knee or ankle at the acute stages of rheumatic arthritis, and found focal lesions of the synovia, focal necrosis of the capsule, thrombosis of the smaller arteries, and endothelial and perivascular reactions comparable with changes found in the heart and in subcutaneous nodules (Figs. 14 to 16). The presence of many small nerves in the joint capsule and surrounding ligaments easily explains the great pain in rheumatic arthritis. The finding of distinct histological lesions in the joint capsule of fully under the influence patient of a neocinchophen, and from whom all clinical signs of arthritis had disappeared, indicates that the essential rheumatic process. may go on in spite of these antiphlogistic drugs.

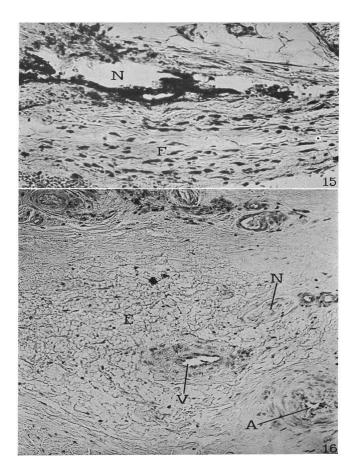

### **Histopatholagy of Chorea Minor**

The relation of St. Vitus' dance, or chorea minor, to rheumatic fever has been discussed for many

years. It has been known that valvular heart disease and chorea were frequently concomitant; also that arthritis and chorea occurred together. The relatively few studies of the brains of chorea patients reported in literature indicate that the chief lesion is vascular in origin<sup>(28)</sup>. Thrombi, proliferation, and perivascular endothelial collections of round cells together With small focal changes in the nervous tissue contiguous to these vessel lesions have been described. The very small amount of connective tissue in the parenchyma of the brain, and the fact that the response of the central nervous system to injury is normally a neuroglia proliferation, would naturally cause a different histological picture in the brain than would be seen elsewhere. The finding, however, of typical Aschofi bodies in the hearts of patients dying from chorea, and the demonstration of subcutaneous fibroid nodules in others who have recovered, all support the viewpoint that the lesions in the various organs are all evidence of tissue response to a common causative agent-~the infective agent, or virus, of rheumatic fever.

Correlation of **Symptoms** and **Histopathological Lesions of Rheumatic Fever** With this conception of the essential pathology of thematic fever, viz. disseminated focal submiliary nodules with edema in the contiguous tissues during the acute stages, combined with lesions of blood vessels, it is not difficult to reconcile the manifold and apparently unrelated manifestations of the disease. It is apparent that the type of response is an effort on the part of the body to limit the activity of the infective agent, a type that in many ways reminds us of the focal lesions of tuberculosis or syphilis. The edema, redness, and local heat seen about the joints with acute arthritis are evidence of an intense tissue reponse, and give the impression that exudation is the most marked feature. These gross clinical signs, however, both spontaneously disappear quickly, and following the exhibition of certain drugs. But small disseminated lesions of a focal character are

2019

evidently present in the periarticular tissue and synovia much the same as in other organs, and are doubtless slower in undergoing complete resolution than the rapid recession of clinical would indicate. pain symptoms The and tenderness of the acute arthritis are probably due to the implication of numerous nerves in the acute exudative process. With the disappearance of edema these extensive symptoms usually disappear; but not infrequently one encounters patients in whom slight pain, stiffness, and tenderness persist in certain joints for weeks or months. These continuing symptoms might easily result from a persistence of focal lesions of a subacute or chronic character. The intensity of the response about the joints is probably an important factor in the complete healing of arthritic lesions. The synovia and perisynovial tissues are rich in blood vessels and hence are in a condition to respond quickly and intensely to numerous small focal injuries. In subcutaneous nodules, on the other hand, the tissue involved is less vascular: acute exudation is less marked than about joints; perivascular cellular proliferation is very prominent; and the more subacute type of response is made evident by a slower disappearance of the evidence of injury. As already mentioned, the absence of nerves in the tissues implicated by subcutaneous nodules easily explains the lack of pain or tenderness about them. With an understanding of what happens about joints and in subcutaneous nodules it is not difficult to construct a picture of the various cardiac lesions. The Aschoff body closely reproduces the changes seen about a single vessel in a subcutaneous nodule. In the heart there is a relatively smaller amount of connective tissue than is present about subcutaneous nodules, and in addition as the submiliary nodules usually occur about small arteries, their microscopic size is easily understood. Again a low degree of vascularity compared with the articular tissues explains the comparatively small amount of exudation; but transitory exudation is suggested by the rapidity with which electrocardiographic

signs of myocardial involvement appear and disappear during the acute stages of rheumatic fever. Partialor complete occlusion of the arterioles would also result in a compromising of the nutrition of the portion of the heart supplied by them. There is also actual destruction of muscle fibers to explain certain symptoms of myocardial disease. It is therefore, probably not overstressing the point to contend that in rheumatic fever disturbance of cardiac function points to the presence of focal lesions in the myocardium or cardiac blood vessels. Focal lesions of the pericardium, if small, may result in a localized pericarditis, and, on the other hand, if widespread, may be followed by extensive exudation. In fact, outpouring of a serofib'rinous exudate is the usual mode of response to extensive injury of large endothelial lined cavities like the pericardium and pleura, even though the character of lesions produced by the causative organisms in other tissues is usually focal in nature; for example, tuberculosis of the pleura or pericardium is ordinarily accompanied by a serofibrinous exudate. The organization of this exudate with the secondary changes incident to such organization is merely the logical outcome of a wide-spread pericarditis. The peculiar character of rheumatic valvular endocarditis is more difficult to reconcile with the other focal lesions of this disease. As already mentioned, if we conceive of edema of the valve occurring as an exudative response about focal rheumatic lesions in the valve substance it is not difficult to see how the endothelium at the line of closure would be injured and small thrombi deposited on the valves at this site of injury. The healing of these thrombi must be necessarily accOmpanied by formation of new blood vessels and fibrous tissue; and with this process there is not only the scarring of the valves leading to a disturbance of their function, but also the production of a locus minoris resistentz'az in or about which subsequent relapses of rheumatic fever are liable to set up new foci of inflammation (Fig. 2). It is only fair to state that we are still uninformed of the exact mechanism by which

2019

chronic inflammation of the valves leads to narrowing funnel-shaped progressive or deformities. The manner in which multiple vascular and perivascular lesions in the brain set up the symptoms of chorea is not entirely clear. ' In chorea, however, there is usually evidence of a widespread encephalitis. Sometimes practically all of the voluntary movements of the body are rendered in coordinate; at other times the symptoms point to a less extensive distribution of pathological process. Nevertheless, the we scarcely ever encounter evidence of large, single lesions in the central nervous system, such as we see in syphilis. The symptoms of implication of the central nervous system by the virus of rheumatic fever, therefore, point to the existence of many small foci, probably in the corpus striatum, but also in the cerebral cortex; we may regard these foci as similar in nature to those found in other tissues of the body. Doubtless comparable lesions in other organs or tissues are not infrequently present<sup>(26,29)</sup>, but are not detected either because they fail to give rise to symptoms or because the usual well marked manifestations of the disease outweigh them in prominence.

### Conclusion

It is apparent that there are two particular sorts of reaction with respect to the body to the infectious operator of rheumatic fever; through, proliferative and exudative. The perivascular proliferative kind of sore, taking after an irresistible granuloma, clarifies the subacute and constant character of the clinical indications in numerous patients with this illness. Stamped exudation of serum into the periarticular tissues and of serum and cells into the joint holes are concomitants of the intense joint inflammation happening with high fever and general inebriation; these intense exudations vanish following the organization of specific medications. However, their vanishing does not mean essentially that all injuries of the proliferative sort have settled. Actually, we realize that these last specified injuries, when present in the subcutaneous tissues, frequently proceed for quite a long time; and from relationship we may reason that they have a comparable steady character in different tissues of the body attacked by the causative operator of rheumatic fever..

### References

- 1. Wiesel, J., Med. Klin., 1923, xix, 163.
- 2. Pitcairn, cited by Wells (4).
- 3. Dundas, D., Med. Chir. Tr., 1809, I, 37.
- 4. Wells, W. C., Tr. Soc. Change Med. also, Chir. Information, 1812, iii, 373.
- 5. Expectation, J., Treatise on the infections of the heart and incredible vessels. New perspective of the physiology of the heart's activity as per which the physical signs are clarified, London, third version, 1839.
- 6. Bouillaud, J. B., Traité clinique du rheumatisme articulaire, Paris, 1840.
- 7. Newsholme, A., Lancet, 1895, I, 589, 657.
- 8. St. Lawrence, W., J. Am. Med. Assn, 1922, lxxix, 2051.
- 9. Triboulct and Coyon, Compt. tear. Soc. bioL, 1898, l, 124.
- 10. Westphal, Wassermann, and Malkoff, Bert. klin. Woch., 1899, xxxvi, 638.
- 11. Poynton, F. J., and Paine, A., Researches on stiffness (gathered papers), London, 1913.
- 12. Herry, Bull. Acad. beam. med. Belg., 1914, xxviii, arrangement 4, 76.
- 13. Rosenow, E. C., J. Taint. Dis., 1914, xiv, 61.
- Quick, H. F., and Kinselia, R. An., Arch. Int. Med., 1917, m'x, 381.
- Thalhimer, W., and Rothschild, M. A., J. Exp. Med., 1914, xix, 417, 429. Rothschild, M. An., and Thalhimer, W., J.
- 16. Exp. Med., 1914, xix, 444.
- 17. Cecil, R. L., J. Exp. Med., 1916, xxiv, 739.
- Baillie, M., The horrible life structures of some iniportant parts of the human body, London, third version, 1797, 46.
- 19. Koeniger, H., Histologische Untersuchungen fiber Endokarditis, in Arb. way. Inst. Leipzig, 1903, No. 2.

- 20. Libman, B., J. Am. Med. Assn., 1923, lxxx, 813.
- 21. Aschofi, L., Verhandl. deutsch. way. Ges., 1904, viii, 46.
- 22. Geipel, P., Deutsch. Curve. klin. Med., 1905, lxxxv, 75.
- 23. Parkinson, J., Gosse, A. H., and Gunson,E. B., Quart. J. Med., 1919-20, xiii, 363 (broad list of sources on exasperates musicality of the heart in intense stiffness)
- 24. Cohn, A. E., and Swift, H. F., J. Exp. Med., 1924, xxxix, 1.
- 25. Barlow, T., and Warner, F., Tr. Web. Med. Cong, 1881, iv, 116.
- 26. Jacki, E., Frankf. Z. Way, 1919-20, xxii,82 (broad survey of writing on the pathology of subcutaneous knobs).
- 27. Fahr, T., Virchows Arch. way. Amt, 1921, ccxxxii, 134.
- 28. Coombs, C., J. Way. what's more, Bact., 1911, xv, 489.
- 29. Greenfield, J. G., and Wolfsohn, J. M., Lancet, 1922, ii, 603 (broad survey of writing on the pathology of chorea).
- Huzulla, T., Verhandl. deutsch. way. Ges., 1914, xvii, 470.