2019

www.jmscr.igmpublication.org Index Copernicus Value: 79.54 ISSN (e)-2347-176x ISSN (p) 2455-0450 crossrefDOI: https://dx.doi.org/10.18535/jmscr/v7i2.170



Journal Of Medical Science And Clinical Research An Official Publication Of IGM Publication

### **Traumatic Posterior Fossa Extradural Hematoma–Experience at a Tertiary Care Centre**

Authors

Vidhya Narasimhan<sup>1\*</sup>, K Deiveegan<sup>2</sup>, R Mohan Kumar<sup>3</sup>

<sup>1</sup>Kilpauk Medical College, Chennai, India <sup>2</sup>SRM Medical College, Chennai, India <sup>3</sup>Directorate of Public Health and Preventive Medicine, Chennai, India Department of Neurosurgery, Madras Medical College, Chennai, India \*Corresponding Author

#### Vidhya Narasimhan

Mailing address: F3, Kanakadhara Tiruvengadam, 7/3, cart track road, T Nagar, Chennai, India, 600017 Email: drvidhya.n@gmail.com, Phone: 9444069453

#### Abstract

Traumatic Posterior Fossa Extradural Hematoma (PFEDH) needs immediate and appropriate management because, the proximity to brain stem and the smaller posterior fossa volume can lead to rapid deterioration of the patient. This study was done to analyse the demographic profile, mode of injury, clinical features and management of PFEDH and the factors associated with outcome. 8512 patients admitted with head injury in 3 year period were studied prospectively. Of the 8512 patients, 702 (8.2%) had EDH. 45 patients (6.4% of EDH) had PFEDH. The Common presenting history were post traumatic loss of consciousness and vomiting. Occipital fracture was found in 82% and Supratentorial extension of PFEDH was found in 18% of cases. 60% of patients underwent surgical evacuation of PFEDH. 89% (40) patients had good outcome (GOS-5) and mortality rate was 8.8% (4). 98% of patients with GCS > 8 had good outcome compared to 25% in patients with  $GCS \le 8$ . Out of 4 patients who expired, 3(75%) had other associated severe intradural injuries. Road Traffic Accident (RTA) was the commonest mode of injury in adults and fall in children. RTA and train accidents were often associated with countercoup intradural hematomas. Volume of PFEDH was an important factor in deciding the line of management. Admission GCS score was the most important predictor of outcome. Children and elderly had good outcome. Associated intradural hematomas led to poorer outcome.

Keywords: Extradural hematoma, head injury.

#### Introduction

Posterior fossa is unique because it contains the brain stem and is smaller in volume than the

supratentorial compartment of the cranium. In the acute scenario of traumatic brain injury, when there is extradural hematoma in the posterior

fossa, there is a risk of early brain stem herniation leading to rapid fall in conscious level and irreversible brain stem dysfunction. Hence, though relatively infrequent in occurrence, early identification and immediate appropriate management of Posterior Fossa Extradural Hematoma (PFEDH) is essential for successful neurotrauma management. In this study the demographic profile, clinical status at admission, management, outcome and prognostic factors of PFEDH are studied prospectively in patients admitted over a period of 3 years.

#### Objectives

- To study the incidence, demographic profile, mode of injury, presenting features and management of PFEDH.
- To analyse factors associated with the outcome of the patients.

### Methods

Patients with head injury treated at the department of neurosurgery, Madras Medical College and Rajeev Gandhi Government General hospital, Chennai for a period of three years were studied. Clinical assessment at admission was done using Glasgow coma scale (GCS) and age adjusted GCS scale for children. Management of the patients was based on institutional guidelines and was individualised for each patient by the treating neurosurgeon. This is a prospective cross sectional study and the study did not influence the line of management.

Conservative management was done to patients admitted with one or more of the following

- ➢ GCS 13 to 15
- Radiological PFEDH volume < 15cc</p>
- No mass effect over 4<sup>th</sup> ventricle or no hydrocephalus
- ➢ No clinical signs or symptoms of ICP

Surgical management was done to patients admitted with one or more of the following

- $\blacktriangleright$  Volume of PFEDH >= 15 cc
- Compression of fourth ventricle with or without hydrocephalus

#### ➢ Low GCS (GCS 12or below)

The outcome was assessed by the Glasgow outcome scale (GOS) at discharge

#### **Inclusion criteria**

All patients admitted in trauma ward in Madras medical college and treated for head injury in the department of neurosurgery from January 2011 to December 2013 were included. Of these, patients with PFEDH were recruited in the study.

#### **Exclusion criteria**

- 1) Patients with polytrauma where nonneurosurgical trauma needed priority of management or surgery
- 2) Non-traumatic PFEDH

**Data collection:** Data was collected through a pre-designed questionnaire by the PI. The clinical information was extracted from the case sheet using a data extraction form

**Data analysis:** Data entry was done in excel and data analysis was done in Epi info7. Proportion and odds ratio with 95% confidence interval were calculated. Dose response odds ratio was calculated using open epi software

### Results

Of the 8512 patients admitted with head injury from Jan 2011 to Dec 2013, 702 (8.2%) patients had EDH. 45 (0.53%) of the head injury patients (6.4% of EDH patients) had PFEDH. 40 (89%) of the 45 patients with PFEDH had good outcome with GOS 5. One (2%) recovered with GOS 3. Mortality rate was 8.8%. (Fig 1)

**Fig 1:** Overview of cases of Posterior Fossa Extra Dural Hematoma in a Tertiary care centre

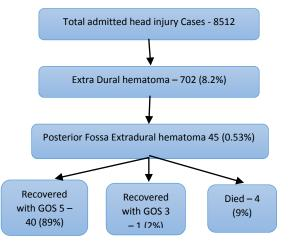

Vidhya Narasimhan et al JMSCR Volume 07 Issue 02 February 2019

2019

PFEDH was seen more in people in the age group of 13 to 60 years (31, 69%), followed by the age group 1 to 12 years (9, 20%). Majority of them were males (39, 87%)

Road traffic accident (RTA) (22, 48%) was the commonest mode of injury followed by fall (18, 40%). RTA was the most common mode of injury in adults, fall in children and elderly. The Common presenting history were post traumatic loss of consciousness (30, 83%) followed by vomiting. 6 (13.6%) patients had GCS less than 8, 2 (7.4%) of them had signs of brainstem dysfunction. Radiological or intra operative fracture was found in 37 (82%) patients. Intra cranial air pockets were found in 10 (22%) patients. Presence or absence of Fracture was found to have no impact on the size of the hematoma.

All three patients brought within one-hour post trauma, had admission GCS > 10 and had good outcome (GOS 5), signifying the importance of very early intervention before deterioration.

All 16 patients with volume of PFEDH < 15cc were managed conservatively and had good outcome (Table 1). With increasing volume the presence of mass effect was found to increase. All 27 who underwent surgery had PFEDH volume more than or equal to 15cc, whereas only 7(26%) of them had GCS 12 or below at admission. With prompt surgical management of PFEDH, out of 7 patients with volume> 30cc, 6(86%) had good outcome (GOS 5). Extension of Extradural hematoma into supratentorial compartment was found in 8(18%) cases and 6(75%) of them were operated.

**Table 1:** Higher PFEDH volume as an indicationfor surgery and as a predictor of outcome in atertiary care centre

Vol of			a	GCS			GOS		
PFEDH in CC	# cases	Mass effect	Surgery done	13- 15	9- 12	<=8	5	3	1
<15	16	0	0	14	2	0	16	0	0
15-29	22	8	21	17	2	3	18	1	3
>=30	7	7	7	5	1	1	6	0	1

**Table 2:** Factors associated with outcome of patients admitted with posterior fossa extra Dural hematoma in a tertiary care hospital

Characteristics	Description	GOS=5	GOS < 5	Odds ratio	95% CI	P Value	
Age	Up to 12 years	11	0		0.39 – undefined	0.22	
	> 12 yrs	29	5		0.39 – undefined		
Admission within 4 hours	Up to 4 hours	14	2	- 0	0.0 5.02	0.242	
	>4 hours	11	0	- 0	0.0 - 5.03	0.342	
EDH Volume	Up to 15 cc	25	1	( 202	0.72,170.0	0.101	
	>15 cc	15	4	6.392	0.73-170.9		
Craniectomy	Yes	23	4	- 0.35	0.01 2.04	0.39	
	No	17	1	0.55	0.01 - 3.04		
0.00	> 8	40	1		13.52 -	0.0000	
GCS -	Up to 8	0	4		undefined	0.0000	
ST Extension	Yes	12	4	0	0 0 80	0.039	
SI Extension	No	18	0	- 0	0 - 0.89		
Mfft	Yes	12	4	0	0.0 0.72	0.02	
Mass effect	No	22	0	- 0	0.0 - 0.72	0.02	

27(60%) patients underwent craniectomy and evacuation of EDH and 18 were managed conservatively. Surgical management was required in 73% of children, 58% of young adults and 33% of elderly. Out of the 27cases operated, 7 (26%) patients were found to have transverse sinus injury, which was controlled during surgery. Associated other intra cranial injuries like contusions brain, subdural hematoma were found in 19(42%) patients. Around half (53%) of these patients had counter coup unilateral or bilateral frontal contusion brain. 3 patients with supratentorial hematomas required supratentorial craniotomy also. Out of 4 patients who expired, 3 (75%) had associated severe intradural injuries (fig 2) (2 supratentorial intracerebral hematomas, 1 brain stem contusion).

### 2019

**Fig 2:** Factors influencing the outcome of Posterior Fossa Extra Dural Hematoma in a Tertiary care centre

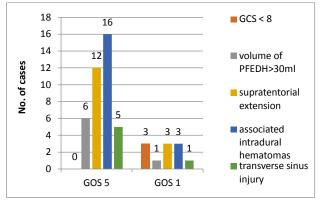

Children and elderly had 100% good outcome (GOS 5). Patients admitted with GCS more than 8 are strongly associated with having GOS 5 at discharge, compared to patients with GCS 8 or lesser ( $p \ value - 0.0000$ ) (Table 2). The dose response analysis of GCS during admission shows that lower the GCS during admission, lesser the GOS at discharge ( $p \ value - 0.0000$ ) (Table 3).

**Table 3:** Glasco-coma scale as a factor associatedwith outcome of patients admitted with posteriorfossa extra Dural hematoma in a tertiary carehospital

Charact eristics	Descripti on	GOS=5	GOS < 5	Odds Ratio	P value	
GCS	Baseline (14-15)	29	1	1		
	I strata (9 - 13) 10		0	Undefined	0.0000	
	II strata (5 – 8)	0	1	0	0.0000	
	III strata (Up to 4)	0	3	0		

### Discussion

Posterior cranial fossa lodges the most vital structure of brain, the brain stem. It is smaller in volume than the supratentorial compartment. Injury to occipital region can cause occipital fracture and PFEDH. When the PFEDH is large or enlarging in size it can cause rapid fall in conscious level and brain stem dysfunction. Therefore the importance of early identification and management of these injuries cannot be overemphasised.

Bozbuga et  $al^{(1)}$  have studied 73 cases of PFEDH and found its incidence to be 10% of EDH cases.

In their study 81% of patients underwent surgical treatment and mortality rate was 5.4%. Malik et  $al^{(2)}$  studied 61 patients of PFEDH admitted in a period of 10 years retrospectively and concluded that good GCS score at admission and paediatric age group had better outcome. Verma et  $al^{(3)}$  have reported 88% good outcome similar to the present study. Mortality rate in our study is 8.8% which is comparable to 11.1% reported by Asanin<sub>(4)</sub>

Though PFEDH forms a small subgroup of EDH patients accounting for 6 to 10%, it needs more urgent management, before irreversible brainstem herniation occurs. This requires vigilant paramedical and medical care right from the site of accident, early shifting to neurosurgical care, high index of suspicion in cases of occipital trauma and prompt management.

Among all the clinico-radiological parameters, volume of PFEDH is the most important factor in deciding the line of management, as also suggested by Prasad et al<sup>(5)</sup>. In this study though all the patients who required surgery had volume of PFEDH more than 15cc, only 25% of them had GCS below 13. This is in line with the observation of Bozbuga et al<sup>(1)</sup> that patients with PFEDH based on radiological should be operated indications without waiting for clinical deterioration, in order to get a good outcome. Corollary to this, majority of patients even with PFEDH volume as high as 30cc or even more have good outcome, with prompt surgical evacuation. This reiterates the value of prompt surgical evacuation of the hematoma as suggested by Gupta et  $al^{(6)}$  and Ersahin et  $al^{(7)}$  and reveals that higher volume of PFEDH per se does not have negative impact on outcome.

Children with PFEDH require surgery more often than adults due to the smaller posterior fossa volume and elderly require surgery less often, as atrophic brain can accommodate more volume. Children have very good outcome, as also stated by Nayil et al<sup>(8)</sup> and Malik et al<sup>(2)</sup>.This can be attributed to the plasticity and better adaptive recovery of children's brain.

Admission GCS score is the single most important predictor of outcome, with GCS more than 8 having strong association with good outcome (GOS 5). GCS at admission is directly proportional to GOS at discharge, better the GCS better the outcome. This is consistent with that reported by Balik et al<sup>(9)</sup>, Jang et al<sup>(10)</sup> and Prusty et  $al^{(11)}$ . Lower GCS indicates loss of brain function which may not be reversed with evacuation of hematoma, hence poorer outcome. Patients with low GCS at admission can be divided into two subsets, one with primary severe irreversible head injury at impact itself and the other with progressive fall in GCS with time, due to enlarging PFEDH, causing secondary brain damage. The second set of patients would have good outcome if intervened before or soon after deterioration. This again reinforces the importance

types of head injuries. In high velocity accidents countercoup injury in form of brain contusion and subdural hematoma are often found. Bifrontal contusion brain is the most common countercoup injury in PFEDH in this study. Intradural countercoup injuries requiring surgery in addition that for PFEDH, are associated with poorer outcome, thus making presence of severe countercoup injury, an independent determinant of poorer outcome. Associated intradural injuries and its severity, was found to be an important determinant of outcome by Balik et al<sup>(9)</sup>, Jang et al<sup>(10)</sup> and Prusty et al<sup>(11)</sup>.

of early intervention of PFEDH compared to other

#### Conclusion

- Conscious level at admission and associated severe intradural injuries are important determinants of outcome.
- Children require surgical management more often but have better outcome than adults.
- Early intervention gives good outcome even in large PFEDH.
- Volume of EDH is the most important factor in deciding the line of management.

### Financial support: Nil

#### References

- Bozbuğa, M., İzgi, N., Polat, G., & Gürel, I. (1999). Posterior fossa epidural hematomas: observations on a series of 73 cases. Neurosurgical review, 22(1), 34-40.
- Malik, N. K., Makhdoomi, R., Indira, B., Shankar, S., & Sastry, K. (2007). Posterior fossa extradural hematoma: our experience and review of the literature. Surgical neurology, 68(2), 155-158. doi:10.1016/j.surneu.2006.10.051
- Verma, S. K., Borkar, S. A., Singh, P. K., Tandon, V., Gurjar, H. K., Sinha, S., ... & Sharma, B. S. (2018). *Traumatic posterior fossa extradural hematoma: Experience at level I trauma center*. Asian journal of neurosurgery, 13(2), 227. doi:10.4103/1793-5482.228536
- Ašanin, B. (2009). Traumatic epidural hematomas in posterior cranial fossa. Acta clinica Croatica, 48(1), 27-30.
- Prasad, G. L., Gupta, D. K., Sharma, B. S., & Mahapatra, A. K. (2015). *Traumatic* pediatric posterior fossa extradural hematomas: a tertiary-care trauma center experience from India. Pediatric neurosurgery, 50(5), 250-256, doi:10.1159/000438488
- 6. Malik, Nayil Khursheed, et al. "Posterior fossa extradural hematoma: our experience and review of the literature." Surgical neurology 68.2 (2007): 155-158, doi:10.1016/j.surneu.2006.10.051
- Gupta, P. K., Mahapatra, A. K., & Lad, S. D. (2002). *Posterior fossa extradural hematoma*. The Indian Journal of Pediatrics, 69(6), 489-494.
- Ersahin, Y., & Mutluer, S. (1993). *Posterior fossa extradural hematomas in children.* Pediatric neurosurgery, 19(1), 31-33, doi:10.1159/000120697
- Balik, V., Lehto, H., Hoza, D., Sulla, I., & Hernesniemi, J. (2010). *Posterior fossa extradural haematomas*. Central European Neurosurgery-Zentralblatt für

Neurochirurgie, 71(04), 167-172, doi:10.1055/s-0030-1249046

- 10. Jang, J. W., Lee, J. K., Seo, B. R., & Kim,
  S. H. (2011). Traumatic *epidural haematoma of the posterior cranial fossa*.
  British journal of neurosurgery, 25(1), 55-61, doi:10.3109/02688697.2010.520759
- Prusty, G. K., & Mohanty, A. (1995). *Posterior fossa extradural haematoma*. Journal of the Indian Medical Association, 93(7), 255-8.

2019