http://jmscr.igmpublication.org/home/ ISSN (e)-2347-176x ISSN (p) 2455-0450 crossref DOI: https://dx.doi.org/10.18535/jmscr/v10i3.25



Journal Of Medical Science And Clinical Research An Official Publication Of IGM Publication

# High Frequency USG and Colour Doppler USG in Scrotal Swelling

Authors

# Dr Kunal Singh<sup>1</sup>, Dr Manish Jaiswal<sup>2</sup>, Dr Sohini Shah<sup>3</sup>

<sup>1</sup>Post graduate trainee, Department of Radiodiagnosis, Katihar Medical College, Katihar <sup>2</sup>Assistant Professor, Department of Radiodiagnosis, Katihar Medical College, Katihar <sup>3</sup>Post graduate trainee, Department of Radiodiagnosis, Katihar Medical College, Katihar

### Introduction

Acute scrotum is described as "acute onset of scrotal discomfort and swelling that necessitates emergency surgery or specialized medicinal care".<sup>[1]</sup> Scrotal swellings are most prevalents in both children and adults.

Acute scrotum can be caused by a multitude of factors. Torsion of the testis, torsion of the appendix testis, epididymo-orchitis, scrotal wall abscess, Fournier's gangrene, scrotal haematoma, testicular tumor, and a variety of other diseases such as "idiopathic scrotal oedema, scrotal fat necrosis, Henoch Schonlein purpura, ischemic orchitis, Because of their incidence and severity, testicular torsion, epididymo-orchitis, and Fournier's gangrene need special attention.

Both testes are located on the surface of the scrotum in a cutaneous bag. Though it is easily accessible for clinical examination, it is difficult to distinguish benign from malignant swellings, as well as intra-testicular from extratesticular swellings, and hydrocele complicates determining the status of the underlying testis.

Clinical indications and symptoms are frequently ambiguous, changeable, and deceptive. As a result, visualizing is extremely useful for problem solving. Clinical assessment of scrotal contents was limited to palpation and trans-illumination until the mid-1970s.

Since Murray Miskin and Jerald Bain published their first report in 1974 on using diagnostic ultrasound to investigate scrotal pathologies, advances in instrumentation and transducer design have progressed to the point where high frequency US is now the modality of choice for investigating scrotal and testicular pathology.<sup>[2]</sup>

CT and MRI are the most used imaging techniques for other body regions, although both have limits in scrotal disorders. High-resolution sonography offers good anatomic information of the scrotal wall, testis, and epididymis; testicular perfusion can be evaluated using color Doppler and power Doppler imaging. Sonography is a non-ionizing, non-invasive imaging technique that is quick, simple, affordable, and widely available. For both acute and non-acute scrotal disorders, high resolution and color Doppler Sonography is now universally regarded as the method of choice for screening and diagnosis.<sup>[3]</sup>

## Aims and Objectives

Until the advent of ultrasonography and its application to scrotal imaging, diagnosis of scrotal pathologic conditions traditionally has been based upon the clinical history and physical examination. Definitive diagnosis is not always possible with clinical examination, especially in patients with a marked inflammatory reaction and it is often difficult to decide whether a palpable scrotal abnormality arises from testicle itself or from extra testicular elements in scrotum.

This study will be an effort in establishing the role of High frequency Ultrasound as an investigating modality in accurately distinguishes between testicular and extra testicular pathology of scrotum.

High frequency gray scale ultrasonography enables only in, identification of morphological alterations that are associated with scrotal disorders. This study will also be an effort in establishing the role of Color Doppler Sonography in evaluation of scrotal pathology.

### **Objectives of the Study**

- To evaluate scrotal pathology with reference to
- Assess the role of High frequency real time ultrasonography in accurately distinguish between Testicular and Extra testicular scrotal masses.
- Assess the role of Color Doppler sonography in evaluation of scrotal pathologies.

### **Materials and Methods**

**Study Design:** Prospective observational study **Study settings:** Department of Radiodiagnosis Katihar Medical College & Hospital, Katihar.

**Place of study:** Katihar Medical College & Hospital, Katihar.

Study period: November 2019 to October 2021.

**Study population:** During the study period, all eligible candidates with scrotal swelling who came to the Department for scrotal USG or Color

Doppler USG and met the inclusion criteria were included in the study.

**Sample Size:** Following ethical committee approval and informed written agreement, the proposed randomised trial was conducted on at least 50 patients with scrotal swelling who came to the Department for scrotal USG or Color Doppler USG throughout the study period and met the inclusion criteria.

**Sample Design:** The patients were selected randomly only after getting the following;

- Institutional ethical committee clearance.
- Written and informed consent from the patients' side who were fully explained about the study procedure.

### Inclusion Criteria:

- Hydrocele
- Pyocele
- Testicular and appendage torsion
- Complete inguinal hernia
- Epididymo Orchitis
- Idiopathic scrotal swelling
- Varicocele
- Intrascrotal mass

#### Exclusion Criteria:

- Cellulitis
- Sexually transmitted diseases such as gonorrhoea and syphilis

**Study Tool:** In this work, a 4 to 18 MHz linear transducer was used to do high-resolution real-time grey scale ultrasonography and a Doppler investigation of the scrotum, while a 1 to 5.0 MHz convex curved array transducer of the PHILIPS EPIQ 5G was used to perform abdominal ultrasonography.

**Methodology:** After receiving clearance and approval from the Institutional Ethics Committee of Katihar Medical College & Hospital, the current study was carried out. The patients' written informed consents were obtained. This prospective observational study was undertaken in the Department of Radiodiagnosis, Katihar Medical College & Hospital, Katihar. The study was conducted out between November 2019 and October 2021. During the study period, 50 instances of scrotal swelling presented to the Department for scrotal USG or Color Doppler USG, all of which met the study's inclusion criteria.

Patients were submitted to an ultrasound examination and patient data, as well as a full physical assessment, prior to being subjected to the procedure. All of these patients had colour Doppler sonography done on a regular basis. Following that, these cases were followed up on and histopathology reports, fine needle aspiration cytology results, surgical findings, and treatment response were all compared. When clinically indicated, follow-up scans were performed in a small number of instances. In cases of undescended testis, abdominal ultrasound scans were used in conjunction with scrotal scans to look for ectopic testis, tubercular Epididymo orchitis cases to look for abdominal tuberculosis, testicular malignancy cases to look for associated pathology, and varicoceles cases to look for any cause of testicular vein obstruction. Wherever indicated. conventional radiography was performed.

Technique for Scanning: After raising the scrotum with a towel wrapped over the thighs and placing the penis on the patient's abdomen and covering it with a towel, scanning was commonly performed in the supine position. In transverse, saggital, and hemiscrotums oblique planes. both were evaluated. Scanning was also performed while the patient was upright and undergoing the Valsalva manoeuvre. In the event of an undescended testis, an encysted hydrocele of the cord, or a varicocele, further scans of the spermatic cord in the scrotal neck and inguinal canal region were obtained.

The following parameters were examined on a regular basis during an ultrasound scan:

• Testicular dimension and size. Testicular contour Normal Diffuse enlargement Focal enlargement

- Testicular echogenicity Normal
- Focal abnormality Hypoechoic Hyperechoic Heterogenous Diffuse abnormality Hypoechoic Hyperechoic Heterogenous • Epididymis Enlargement -- Diffuse Focal --- Head Body Tail Echogenicity Focal abnormality Hypoechoic Hyperechoic Heterogenous Diffuse abnormality Hypoechoic Hyperechoic

Heterogenous

- Scrotal wall thickness
- Presence or absence of any collection in scrotal sac
- Presence or absence of any dilated veins
- Doppler assessment of Testes, Epididymis and vascular structures
- Presence of any anomalies in scrotum.

**Statistical Analysis:** Data was double-checked for accuracy and completeness before being coded and entered into version 23.0 of the Statistical Package for the Social Sciences for analysis. Frequency tables, cross tabulations, and figures are used to present the findings. Categorical data is expressed as a percentage of a frequency. The mean and standard deviation of continuous data with a normal distribution was shown.

# **Results and Observations**

 Table 1: Age Distribution

| Age Group   | Frequency  | Percentage |
|-------------|------------|------------|
| <10 years   | 2          | 4.0        |
| 10-20 years | 4          | 8.0        |
| 21-30 years | 14         | 28.0       |
| 31-40 years | 11         | 22.0       |
| 41-50 years | 9          | 18.0       |
| 51-60 years | 5          | 10.0       |
| 61-70 years | 3          | 6.0        |
| >70 years   | 2          | 4.0        |
| Total       | 50         | 100.0      |
| Mean Age    | 37.7±15.89 |            |

Figure 1: Age Distribution

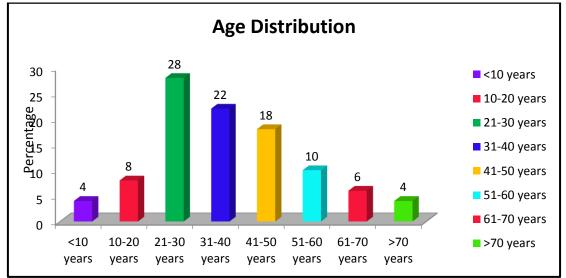

Age distribution of the study participants is presented in **Table 1**. In our study the highest numbers of patients were in their second and third decade of life. Majority of the study subjects were in the age group of 21-30 years (28%) and 31-40 years (22%). Next common age group was 41-50 years constituted 18% patients while 51-60 years age group constituted 10% patients. The mean age of the study subjects was 37.7 years.

## Table 2: Clinical Presentation

| Clinical Presentation         | Frequency | Percentage |
|-------------------------------|-----------|------------|
| Scrotal Swelling              | 32        | 64.0       |
| Pain in Scrotum               | 15        | 30.0       |
| Pain and scrotal swelling     | 14        | 28.0       |
| Infertility                   | 10        | 20.0       |
| Absent testis in scrotal sac  | 5         | 10.0       |
| Pain swelling and fever       | 4         | 8.0        |
| Trauma                        | 2         | 4.0        |
| Pain and itching over scrotal | 2         | 4.0        |

## Figure 2: Clinical Presentation

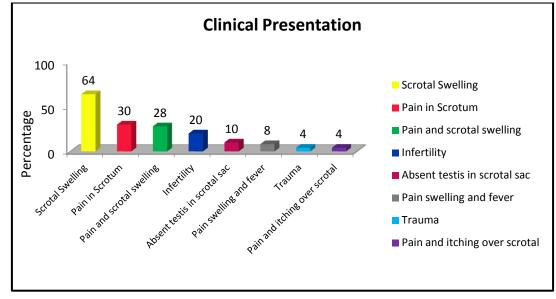

The cases presented with various clinical presentations with frequency are depicted in **Table 2**. Commonest clinical presentation was scrotal swelling (32 cases -64%), followed by only scrotal pain (15 cases - 30%) and then pain and

scrotal swelling both in 14 cases (16%), infertility was found in 10 cases (20%). The other clinical presentations were absent testis in scrotal sac (10%), pain swelling and (fever (8%), trauma (4%) and pain and itching over scrotal (4%).

### **Table 3: Laterality**

| Laterality | Frequency | Percentage |
|------------|-----------|------------|
| Left       | 24        | 48.0       |
| Right      | 18        | 36.0       |
| Bilateral  | 8         | 16.0       |
| Total      | 50        | 100.0      |

Figure 3: Laterality

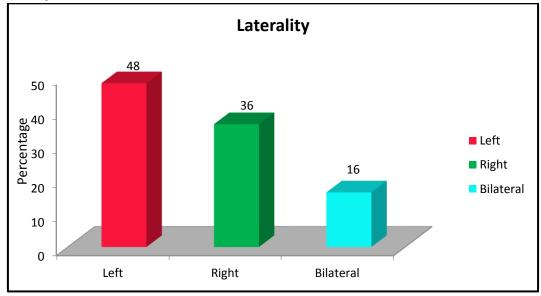

Regarding the laterality of the lesion the number of scrotal lesions seen on the left side were 24 (48%), on the right side were 18 (36%) and in bilateral locations were 8 (16%). Data is provided in **Table 3**.

2022

### Table 4: Type of Lesion

| Type of Lesion                      | Frequency | Percentage |
|-------------------------------------|-----------|------------|
| Extra testicular                    | 41        | 82.0       |
| Intra testicular                    | 5         | 10.0       |
| Intra testicular + Extra testicular | 4         | 8.0        |
| Total                               | 50        | 100.0      |

### Figure 4: Type of Lesion

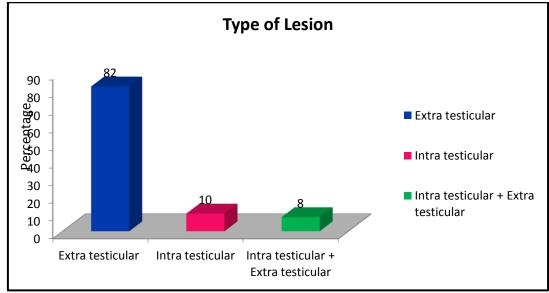

In the present study there were 41 (82%) extra testicular and 5 (10%) intra testicular lesions. In 54 (8%) cases, abnormality was noted in both intra- and extra testicular regions. Data regarding the above is depicted in **Table 4**.

**Table 5:** Non-neoplastic Extra Testicular Pathologies (n=41)

| Pathology          | Frequency | Percentage |
|--------------------|-----------|------------|
| Hydrocele          | 21        | 51.2       |
| Varicocele         | 10        | 24.4       |
| Inflammatory       | 4         | 9.7        |
| Epididymal cyst    | 2         | 4.9        |
| Hernia             | 2         | 4.9        |
| Undescended Testis | 1         | 2.4        |
| Trauma             | 1         | 2.4        |
| Total              | 41        | 100.0      |

2022

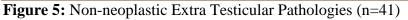

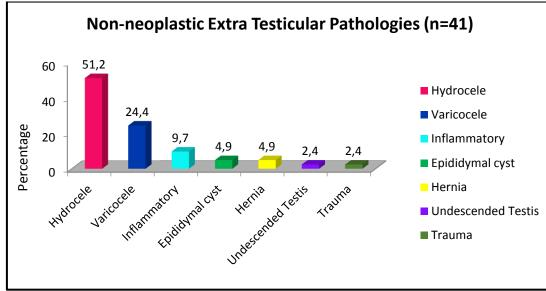

Among 41 non-neoplastic scrotal swellings, hydrocoele is the commonest pathology noted in 21 cases (51.2%) followed by varicocele found in 10 (24.4%) cases. inflammatory lesion was seen in 4 (9.7%) cases while epididymal cyst and hernia was present among 4.9% (4) patients. Data is presented in **Table 5**.

### **Table 6:** Type of Hydrocele (n=21)

| Type of Hydrocele | Frequency | Percentage |
|-------------------|-----------|------------|
| Primary           | 7         | 33.3       |
| Secondary         | 10        | 47.6       |
| Congenital        | 2         | 9.5        |
| Encysted          | 2         | 9.5        |
| Total             | 21        | 100.0      |

Figure 6: Type of Hydrocele (n=21)

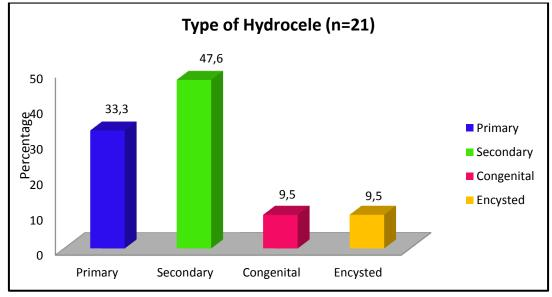

2022

The spectrum of hydrocele is shown in **Table 6**, totally 21 cases of hydroceles found in 41 cases of total scrotal pathologies, out of which secondary hydrocele was commonest (10cases, 47.6%),

followed by 7 (33.3%) cases of primary hydrocele and 2 (9.5%) cases of congenital hydrocele and 2 (9.5%) cases of encysted hydrocele of cord.

| Type of Vericocele | Frequency | Percentage |
|--------------------|-----------|------------|
| G1                 | 5         | 50.0       |
| G2                 | 4         | 40.0       |
| G3                 | 1         | 10.0       |
| G4                 | 0         | 0.0        |
| Total              | 10        | 100.0      |

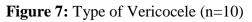

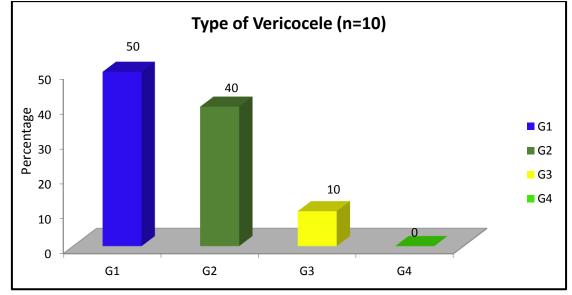

The spectrum of varicocele distribution is depicted in **Table 7**. Varicoceles noted in 10 out of 41 cases of scrotal pathology (24.4%). Out of 10 cases, Grade 1 varicocele was noted in 5 cases (50%), Grade 2 varicocele was found in 4 (40%)cases and Grade 3 varicocele in 1 (10%) case.

| Table 8:  | Inflammatory | v Scrotal | Pathology | (n=14)   |
|-----------|--------------|-----------|-----------|----------|
| I able 0. | Innannatory  | Derotar   | I amonogy | (11-1-1) |

| Inflammatory Scrotal Pathology | Frequency | Percentage |  |  |  |
|--------------------------------|-----------|------------|--|--|--|
| Acute epididymitis             | 7         | 50.0       |  |  |  |
| Acute epididmyo-orchitis       | 3         | 21.4       |  |  |  |
| Acute orchitis                 | 1         | 7.1        |  |  |  |
| Chronic epididymitis           | 1         | 7.1        |  |  |  |
| Chronic epididymo orchitis     | 1         | 7.1        |  |  |  |
| Scrotal filariasis             | 1         | 7.1        |  |  |  |
| Total                          | 14        | 100.0      |  |  |  |

Figure 8: Inflammatory Scrotal Pathology (n=14)

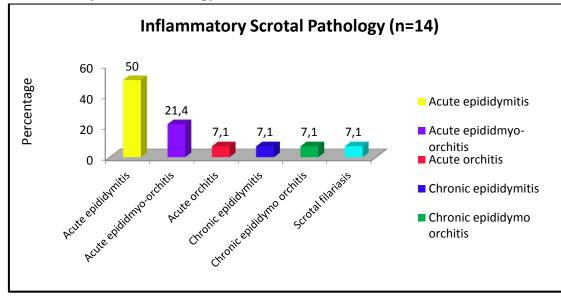

In our study, out of 50 cases, 14 cases were detected to have inflammatory scrotal pathology on high frequency US and Doppler study. Acute epididymitis was the commonest inflammatory pathology detected noted in 7 cases (50%). Next, most frequent inflammatory pathology detected

was acute epididymo-orchitis noted in 3 cases (21.4%). Other detected inflammatory pathology includes, scrotal filariasis 1 case, acute orchitis 1 case, chronic epididymitis 1 case and chronic epididymo-orchitis in 1 case. Data regarding the above is provided in **Table 8**.

| Table 9: High Resolution | Ultrasonographic                        | findings of I | Inflammatory Scrotal Pat | hology |
|--------------------------|---|---------------|--------------------------|--------|
|                          | - · · · · · · · · · · · · · · · · · · · |               |                          | 0,     |

| Findings                        | Acute<br>Epididymitis | Acute<br>Orchitis | Acute Epididymo-<br>Orchitis | Chronic<br>Epididymitis | Chronic Epididymo-<br>Orchitis |
|---------------------------------|-----------------------|-------------------|------------------------------|-------------------------|--------------------------------|
| Hyperechoic                     | 1                     | 0                 | 0                            | 0                       | 0                              |
| Hypoechoic                      | 4                     | 1                 | 2                            | 0                       | 0                              |
| Isoechoic                       | 0                     | 0                 | 0                            | 0                       | 0                              |
| Heterogenous                    | 2                     | 0                 | 1                            | 1                       | 1                              |
| <b>Epididymal Calcification</b> | 0                     | 0                 | 0                            | 0                       | 0                              |
| Total                           | 7                     | 1                 | 3                            | 1                       | 1                              |

High frequency US findings of inflammatory scrotal pathology are depicted in **Table 9**. In acute epididymitis we found hypoechogenecity in 4

acses and hyperechognecity in 1 case. In acute epididymitis orchitis hypogenecity was found in 2 cases and heterogenous echotexture in 1 case.

| Table 10: Colour | Doppler finding | s of Inflammatory           | Scrotal Pathology |
|------------------|-----------------|-----------------------------|-------------------|
|                  | - oppier menne  | <i>s</i> or <i>minute i</i> | Seretar rationed) |

| Findings                        | Acute<br>Epididymitis | Acute<br>Orchitis | Acute<br>Epididymo-<br>Orchitis | Chronic<br>Epididymitis | Chronic<br>Epididymo-<br>Orchitis |
|---------------------------------|-----------------------|-------------------|---------------------------------|-------------------------|-----------------------------------|
| Focal increase in vascularity   | 4                     | 1                 | 1                               | 0                       | 0                                 |
| Diffuse increase in vascularity | 3                     | 0                 | 2                               | 1                       | 0                                 |
| Focal decrease in vascularity   | 0                     | 0                 | 0                               | 0                       | 0                                 |
| Diffuse decrease in vascularity | 0                     | 0                 | 0                               | 0                       | 0                                 |
| Normal Vascularity              | 0                     | 0                 | 0                               | 0                       | 1                                 |
| Total                           | 7                     | 1                 | 3                               | 1                       | 1                                 |

# JMSCR Vol||10||Issue||03||Page 150-166||March

2022

Colour findings of inflammatory scrotal pathology are depicted in **Table 10**. In acute epididymitis we found focal increase in vascularity in 4 acses and diffuse increase in vascularity in 3 cases. In acute epididymitis orchitis we found focal increase in vascularity in 1 case and diffuse increase in vascularity in 2 cases.

### Illustrations

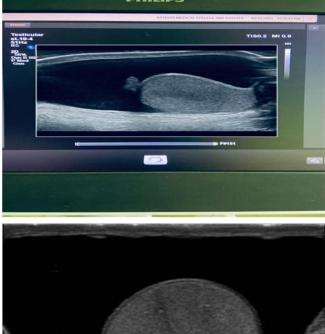

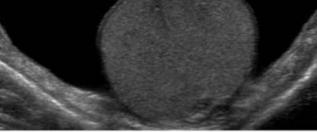

Case of hydrocele

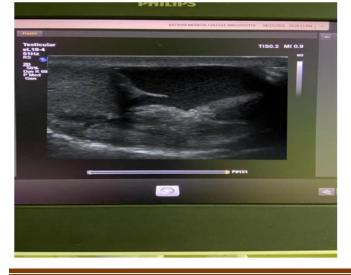

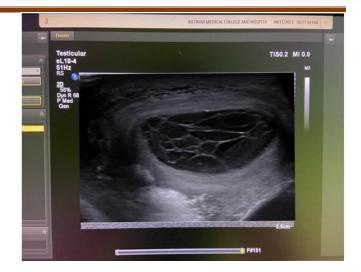

## Case of pyocele

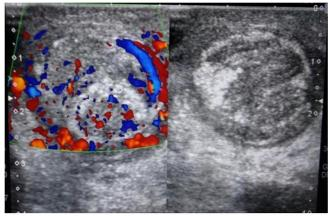

# Case of testicular and appendage torsion

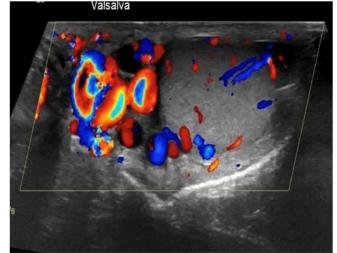

Dr Kunal Singh et al JMSCR Volume 10 Issue 03 March 2022

# JMSCR Vol||10||Issue||03||Page 150-166||March

# Case of varicocele

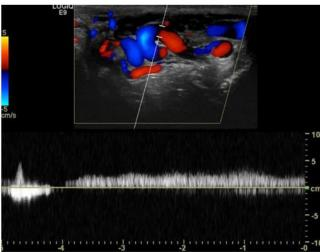

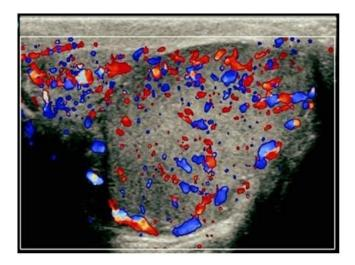

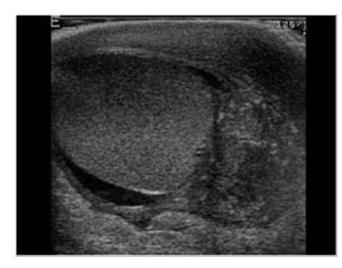

# Case of Epididymo Orchitis

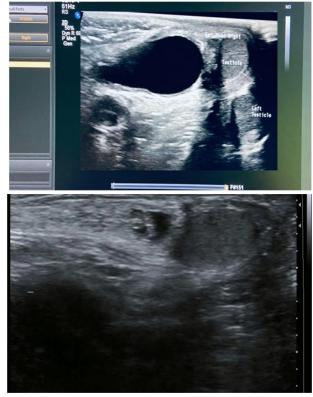

## Case of complete inguinal hernia

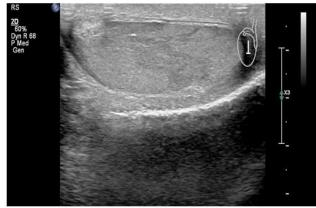

#### Case of intrascrotal mass

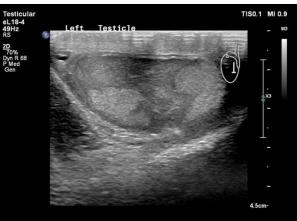

## Discussion

Physical examination alone may be insufficient in the clinical examination of scrotal edema due to discomfort, swelling, or extensive distortion of scrotal contents. Clinical indications and symptoms are frequently ambiguous, changeable, and deceptive. <sup>[4]</sup> In some patients with a big hydrocele when the testis cannot be palpated and the condition of the testis cannot be determined after a clinical examination, the reason of the patient's symptom may remain a mystery. Transillumination testing can easily diagnose hydrocele, however the cause of hydrocele, whether idiopathic, infective, or linked to malignancy, cannot be determined.<sup>[5]</sup>

Scrotal edema has two types of causes: acute and non-acute. Torsion, trauma, abscess, and orchitis are all examples of acute causes. Hydrocele, scrotal hernia, lymphocele, and other non-acute causes include these. Testicular and extratesticular scrotal lesions are two types of scrotal lesions. Torsion, trauma, neoplasms, and inflammatory diseases are the most prevalent testicular lesions. The spermatic cord, epididymis, and scrotal wall are all examples of extratesticular lesions. Extratesticular masses are nearly generally benign, however intratesticular solid masses might be cancerous.

Prompt diagnosis is necessary to separate surgically correctable lesions from lesions that can be managed medically. To identify these processes, high-resolution ultrasonography and Color Doppler Ultrasonography are very useful. **Murray Miskin, Martin Buckspan, and Jerald Bain** published the first report on using diagnostic ultrasound to investigate scrotal pathologies. Since then, advances in instrumentation and transducer design have progressed to the point where high frequency US is the modality of choice for investigating scrotal and testicular pathology.<sup>[6,7]</sup>

A quick development of scrotal pain could indicate a dangerous condition such as testicular torsion or epididymitis. Torsion may require surgery, whereas epididymitis requires antibiotic treatment. Torsion can cause lasting injury to the testis if left untreated, and if it is inflammatory, it can lead to abscess formation. <sup>[8]</sup> We can detect whether a scrotal mass is Intratesticular or Extratesticular using sonography in patients with scrotal masses. It is also possible to determine is cystic. whether the tumour solid. or complicated. Non-invasive, easy reproducibility, rapid assessment with real-time examination capability, easy availability, inexpensive, and radiation-free are all advantages of ultrasonography in the evaluation of scrotal disorders.

Computed tomography has the disadvantage of exposing the gonads to ionising radiation, necessitating the use of contrast media, and being a somewhat expensive method. Magnetic Resonance Imaging (MRI) is both costly and difficult to get, despite the fact that it delivers better cross-sectional information. As a result, USG is the indisputable first line of defence for scrotal diseases.<sup>[9]</sup>

Ultrasound with Color Doppler, magnetic resonance imaging, testicular angiography, and radioisotope tests are now the most common first-line investigations for scrotal diseases.<sup>[10]</sup>

The creation of a sonogram using a highfrequency linear transducer and colour Doppler is a significant step forward in scrotal pathology evaluation. The testicles are exposed to radiation during computed tomography, and MRI is not widely available. <sup>[11]</sup> Ultrasound with colour Doppler is therefore the best method for assessing scrotal diseases. It's a straightforward, noninvasive, repeatable, widely available, and very inexpensive test that doesn't expose the testes to radiation.<sup>[12]</sup>

As a result, the current study was carried out with the goal of determining the utility of high frequency grey scale US and colour Doppler study in the diagnosis of various scrotal diseases. During the study period, 50 cases instances of scrotal edoema presented to the Department for scrotal USG or Color Doppler USG, all of which met the study's inclusion criteria.

The majority of patients in our study were in their second and third decades of life. The majority of the study participants were between the ages of 21 and 40 years old (28 percent) and 31 and 40 years old (31 percent) (22 percent). The next most common age group was 41-50 years, which accounted for 18% of patients, and 51-60 years, which accounted for 10% of patients. The average age of the participants was 37.7 years.

Thinyu et al. found a similar age group distribution of scrotal diseases in their research of 110 cases.<sup>[13]</sup>

The similar study was reported by **Prasad B et al.** In their research, they foundThe age range of 30 to 40 years old is the most usually involved (38 percent ). The age range of 0-10 years had the smallest number of patients (4 percent ). <sup>[14]</sup>

**Borah K et al.** reported in their study that The age group of 31 to 40 years old had the most cases (29 cases, or 29 percent), followed by 21 to 30 years old (27 cases - 27 percent). Sixty-six percent of the population is between the ages of 21 and 40.<sup>[6]</sup> In their study on age groups, **Navale S et al** observed that the age distributions of cases in their study ranged from 1 to 90 years. The age group of 21 to 30 years old had the most cases (18 cases, or 36 percent), followed by 31 to 40 years old (9 cases, or 18 percent). As a result, the age range of 21 to 40 years accounts for 54% of our patients.<sup>[15]</sup>

Patients presented with a variety of clinical symptoms. Scrotal swelling was the most common clinical manifestation (32 cases, or 64 percent), followed by scrotal pain (15 cases, or 30 %), discomfort and scrotal swelling combined in 14 cases (16 %), and infertility in 10 cases (20 %). Other clinical manifestations were missing testis in the scrotal sac (10%), discomfort swelling and fever (8%), trauma (4%), and soreness and itching over the scrotal area (4% ).

Swelling, soreness, fever, and infertility were all prevalent symptoms in the **study by Prasad B et al**, with swelling being the most common.<sup>[16]</sup>

The most prevalent clinical presentation in the study by **Borah K et al** was a combination of symptoms such as pain and scrotal edoema, which occurred in 34 instances (34%), and a combination of discomfort, swelling, and fever in four cases (4%).

In a research conducted by **Navale S et al.**, the most common clinical presentation was scrotal edoema (17 cases, 34%), followed by just scrotal pain (15 cases, 30%), and then infertility in 8 instances  $(16\%)^{.[17]}$ 

Scrotal lesions were seen on the left side 24 % of the time, on the right side 18 percent of the time, and in bilateral locations 8 percent of the time (16 %).

Prasad B et al found that 45 percent of scrotal lesions were identified on the left side, 35 percent on the right side, and 20 percent in bilateral locations (16.67 %).<sup>[18]</sup>

There were 41 extra testicular lesions (82%) and 5 intra testicular lesions (10%) in this study. Anomalies were found in both the intra- and extra-testicular areas in 54 (8%) of the cases.

**Borah K et al** found 82 additional testicular and 10 testicular lesions in their investigation. Anomalies were found in both the intra- and extratesticular areas in eight of the instances.<sup>[19]</sup>

Non-neoplastic scrotal swellling was observed in 41 of the 50 cases studied. Hydrocoele is the most prevalent pathology among 41 non-neoplastic scrotal swellings, accounting for 21 (51.2%) of the total, followed by varicocele in 10 (24.4%) of the cases. Inflammatory lesions were seen in 4 (9.7%) of the cases, whereas epididymal cysts and hernia were found in 4.9 percent (4) of the cases.

A prospective investigation of 20 patients was undertaken by **Donald P Orr et al.** Hydrocele was the most common diagnosis (34.2 %) among the 21 abnormal testes, followed by epididymoorchitis.<sup>[84]</sup> In a study of 62 individuals, Arger et colleagues discovered the following pathologies: inflammation in 16 cases (26%), and non-inflammatory swellings in 45 cases (67 %).<sup>[20]</sup>

**Richie et al** observed inflammatory lesions in 31 instances (243 testicles) and non-inflammatory swellings in 75 cases in their ultrasonography investigation of 124 patients (243 testicles).<sup>[21]</sup>

Secondary hydrocele was the most prevalent type of hydrocele (10 instances, 47.6%), followed by 7 (33.3%) cases of original hydrocele, 2 (9.5%) cases of congenital hydrocele, and 2 (9.5%) cases of encysted hydrocele of cord. These findings are comparable to those of **Arger et al. and Willscher et al.** in prior research. <sup>[22,23]</sup>

In a retrospective analysis of 72 cases of extra testicular lesions and 48 cases of intratesticular lesions to determine the causes of intra-scrotal disease, **Arjhansari K, Vises N, et**<sup>al</sup> found that hydrocele was the most common pathology.<sup>[24]</sup>

**Dohrethy FJ** found minute particles in 62 percent of hydrocele patients in a study of 70 individuals. These were insignificant cholesterol crystals. <sup>[25]</sup> In their investigation, Borah K et al discovered that the most common pathology observed in this study was hydrocele, which was seen in 40 individuals (40 percent of cases). In 30 patients, it was found unilaterally, while in 10 patients, it was found bilaterally. <sup>[26]</sup>

**Navale S et al** found 14 cases of hydrocele, the most prevalent of which was secondary hydrocele (7 cases, 50%), followed by 5 cases of original hydrocele and one case of congenital hydrocele/ encysted hydrocele of the cord. The majority of hydroceles have clear anechoic collections, the majority of secondary hydroceles have internal echoes, and only a few have septations. <sup>[27]</sup>

**Prasad B et al.** reported, Hydrocele was the most common cause of scrotal pathologies (n=31, 25.83 %), followed by epididymal cyst (n=20, 16.67 %), epididymo-orchitis (n=16, 13.33%), epididymitis (n=9, 7.5%), funiculitis (n=8, 6.67%), varicocele (n=7, 5.83%), pyocele (n=6, 5%), <sup>[82]</sup>

If the high-frequency grey scale US showed 2 or more, a varicocele was evident. When retrograde flow was found inside the pampiniform plexus spontaneously and/or during Valsalva manoeuvre, colour Doppler US was used to determine if a varicocele was present. <sup>[28]</sup> Patients exhibiting symptoms such scrotal enlargement, as discomfort, and infertility were found to have varicocele. Varicoceles were found in 10 of the 41 cases of scrotal disease studied (24.4 %). Grade 1 varicocele was detected in 5 (50%) of the 10 cases, Grade 2 varicocele in 4 (40%) of the cases, and Grade 3 varicocele in 1 (10%) of the cases.

**Navale S et al** found that different grades of varicocele were seen in 6 instances, with grade 1 varicocele being the most common (3 cases– 50%). Two patients demonstrated pathological abnormalities in semen analysis in the form of Oligospermia or Aesthenospermia, out of six HRCD confirmed cases of varicocele. <sup>[29]</sup> These findings matched those of prior studies. <sup>[29-30]</sup>

In our investigation, 14 individuals out of 50 were found to have inflammatory scrotal disease on high-resolution US and Doppler imaging. The most frequent inflammatory pathology found in 7 patients was acute epididymitis (50 %). The most common inflammatory pathology found was acute epididymo-orchitis, which was found in three patients (21.4%). Scrotal filariasis was identified in one instance, acute orchitis in another, chronic epididymitis in another, and chronic epididymoorchitis in another.

In a study of 45 individuals, **Horstman Middleton and Nelson et al** discovered acute epididymitis in 25 cases (56 %), acute epididymoorchitis in 19 cases (42 percent), and acute orchitis in 1 case (2 %). There was no evidence of chronic epididymo-orchitis. <sup>[31]</sup>

Lerner et al identified acute epididymitis in three patients (60%) and acute epididymo-orchitis in two patients in their small series of five cases of acute inflammatory disorders of the scrotum (40%).<sup>[32]</sup>

**Farriol et al identified** epididymitis in 11 instances (44%), epididymo-orchitis in 10 cases (40%), orchitis in 2 cases (8%), and funiculitis in 2 cases in their research of 25 cases of acute inflammatory disease of the scrotum utilising high-resolution grey scale and power Doppler sonographic analysis (8%).<sup>[33]</sup>

**Borah K et al** found that out of 100 individuals, 26 had inflammatory scrotal disease on high frequency US and Doppler imaging. In 13 patients, acute epididymitis was the most prevalent inflammatory disease found (50%). The most common inflammatory pathology found was acute epididymo-orchitis, which was found in 5 patients (19.2 %). Scrotal filariasis was discovered in two cases, acute orchitis in two cases (7.7%), chronic epididymitis in two cases (7.7%), and chronic epididymo-orchitis in two cases (7.7%). <sup>[34]</sup>

In cases of acute epididymitis, ultrasonographic findings revealed hypoechogenecity in four cases and hyperechogenecity in one. Hypogenecity and heterogeneous echotexture were detected in two cases of acute epididymitis orchitis. In acute epididymitis, we identified a localised increase in vascularity in four cases and a widespread rise in vascularity in three cases, according to colour findings scrotal diseases. doppler of We discovered a localised increase in vascularity in one case and a widespread increase in vascularity in two cases with acute epididymitis orchitis. The findings of high-frequency US sonography and colour Doppler sonography are similar to those of Kim S H et al.<sup>[35]</sup>

**Borah K et al** detected diffuse hypoechogenicity with diffuse increase in vascularity and size of epididymis in their research of cases of acute epididymitis,<sup>[36].</sup> These findings are comparable to Horstman et al in their analysis of 45 patients (51 hemiscrotum) and Farriol et al5 in their investigation of 11 cases.<sup>[36]</sup>

In four cases of acute epididymo-orchitis, they found diffuse hypoechogenicity with diffuse increases in vascularity, one case had heterogeneous echotexture, one case had focal increases in vascularity, and the epididymis size was raised in all four cases. Horstman et al. found similar results in a study of  $45^{[36]}$  patients (51 hemiscrotum) and Farriol et al. found similar results in a study of 11 instances.

According to Navale S et al, the most common inflammatory pathology detected was acute epididymo-orchitis with funiculitis and acute epididymitis, which were found in 4 cases each (40%), followed by chronic epididymo-orchitis with funiculitis and chronic epididymitis, which were found in 1 case each (10%), and funiculitis in 1 case. The most prevalent result on highresolution US and colour Doppler appearance is heterogeneous echo-pattern of epididymis in acute epididymitis (4 cases out of 10) and heterogeneous echo pattern of testis and epididymis in acute epididymo-orchitis (4 cases out of 10). (3 cases out of 10). Its findings are comparable to those of other studies.<sup>[37]</sup>

## Conclusion

At the end of the study we come to the conclusion that:

- High resolution USG and color Doppler both are considered as noninvasive, cheap and rapid. It is also repeatable and has no radiation. It is an accurate diagnostic imaging modality which is suitable for both diagnostic proposes and for follow up of various scrotal pathologies.
- In acute scrotal inflammatory pathology when it is difficult to diagnose clinically, high frequency sonography along with colour Doppler studies helped by demonstrating the altered morphology in diseased scrotum. Both intratesticular as well as extra testicular mass can be differentiated by high frequency real-time sonography with colour Doppler studies with high accuracy and sensitivity.

### References

- 1. William C S.Acute scrotal pathology. Surg C1N America 1982; 62 (6) : 955-970.
- Miskin M and Bain J: B-mode ultrasonic examination of the testes. Journal of Clinical Ultrasound, 1974 Dec; 2(4):307-11.
- Dogra VS, Gottlieb RH, Oka M, Rubens DJ. Sonography of the scrotum. Radiology 2003; 227: 18–36.
- 4. Thomas RD, Dewbury KC. Ultrasound appearances of the rete testis. *Clin Radiol.* 1993;47:121–124.
- 5. Dogra VS, Gottlieb RH, Oka M, Rubens DJ. Sonography of the scrotum. *Radiology*. 2003;227:18–36.
- Horstman WG, Middleton WD, Melson GL, Siegel BA. Color Doppler US of the scrotum. *Radiographics*. 1991;11:941– 957.
- Burks DD, Markey BJ, Burkhard TK, Balsara ZN, Haluszka MM, Canning DA. Suspected testicular torsion and ischemia: evaluation with color Doppler sonography. *Radiology*. 1990;175:815– 821.
- Middleton WD, Siegel BA, Melson GL, Yates CK, Andriole GL. Acute scrotal disorders: prospective comparison of color Doppler US and testicular scintigraphy. *Radiology*. 1990;177:177– 181.
- Luker GD, Siegel MJ. Color Doppler sonography of the scrotum in children. AJR Am J Roentgenol. 1994;163:649–655.
- 10. Caesar RE, Kaplan GW. Incidence of the bell-clapper deformity in an autopsy series. *Urology*. 1994;44:114–116.
- Middleton WD, Middleton MA, Dierks M, Keetch D, Dierks S. Sonographic prediction of viability in testicular torsion: preliminary observations. J Ultrasound Med. 1997;16:23–27.

- Eaton SH, Cendron MA, Estrada CR, Bauer SB, Borer JG, Cilento BG, et al. Intermittent testicular torsion: diagnostic features and management outcomes. J Urol. 2005;174(4 Pt 2):1532–1535.
- Chan PT, Schlegel PN. Inflammatory conditions of the male excurrent ductal system. Part II. J Androl. 2002;23:461– 469.
- 14. Buckley JC, McAninch JW. Use of ultrasonography for the diagnosis of testicular injuries in blunt scrotal trauma. *J Urol.* 2006;175:175–178.
- Cohen HL, Shapiro ML, Haller JO, Glassberg K. Sonography of intrascrotal hematomas simulating testicular rupture in adolescents. *Pediatr Radiol.* 1992;22:296– 297.
- 16. Cass AS, Luxenberg M. Testicular injuries. *Urology*. 1991;37:528–530.
- Bhandary P, Abbitt PL, Watson L. Ultrasound diagnosis of traumatic testicular rupture. *J Clin Ultrasound*. 1992;20:346–348.
- 18. Gooding GA, Leonhardt W, Stein R. Testicular cysts: US findings. *Radiology*. 1987;163:537–538.
- 19. Dogra VS, Gottlieb RH, Rubens DJ, Oka M, Di Sant Agnese AP. Testicular epidermoid cysts: sonographic features with histopathologic correlation. *J Clin Ultrasound*. 2001;29:192–196. ]
- Langer JE, Ramchandani P, Siegelman ES, Banner MP. Epidermoid cysts of the testicle: sonographic and MR imaging features. *AJR Am J Roentgenol*. 1999;173:1295–1299.
- 21. Woodward PJ, Schwab CM, Sesterhenn IA. From the archives of the AFIP: extratesticular scrotal masses: radiologic-pathologic correlation. *Radiographics*. 2003;23:215–240.
- 22. Fu YT, Wang HH, Yang TH, Chang SY, Ma CP. Epidermoid cysts of the testis:

# JMSCR Vol||10||Issue||03||Page 150-166||March

diagnosis by ultrasonography and magnetic resonance imaging resulting in organ-preserving surgery. *Br J Urol.* 1996;78:116–118.

- 23. Moghe PK, Brady AP. Ultrasound of testicular epidermoid cysts. *Br J Radiol.* 1999;72:942–945.
- 24. Eisenmenger M, Lang S, Donner G, Kratzik C, Marberger M. Epidermoid cysts of the testis: organ-preserving surgery following diagnosis by ultrasonography. *Br J Urol.* 1993;72:955–957.
- 25. Hricak H, Filly RA. Sonography of the scrotum. *Invest Radiol.* 1983;18:112–121.
- 26. Rifkin MD, Kurtz AB, Goldberg BB. Epididymis examined by ultrasound. Correlation with pathology. *Radiology*. 1984;151:187–19
- Jarvis LJ, Dubbins PA. Changes in the epididymis after vasectomy: sonographic findings. *AJR Am J Roentgenol*. 1989;152:531–534.
- Holden A, List A. Extratesticular lesions: a radiological and pathological correlation. *Australas Radiol.* 1994;38:99–105.
- 29. Reddy NM, Gerscovich EO, Jain KA, Le-Petross HT, Brock JM. Vasectomy-related changes on sonographic examination of the scrotum. *J Clin Ultrasound*. 2004;32:394–398.
- 30. Frates MC, Benson CB, Stober SL. Mobile echogenicities on scrotal sonography: is the finding associated with vasectomy? J Ultrasound Med. 2011;30:1387–1390.
- 31. Meacham RB, Townsend RR, Rademacher D, Drose JA. The incidence of varicoceles in the general population when evaluated by physical examination, gray scale sonography and color Doppler sonography. *J Urol.* 1994;151:1535–1538.

- 32. Black JA, Patel A. Sonography of the abnormal extratesticular space. *AJR Am J Roentgenol.* 1996;167:507–511.
- 33. Rudloff U, Holmes RJ, Prem JT, Faust GR, Moldwin R, Siegel D. Mesoaortic compression of the left renal vein (nutcracker syndrome): case reports and review of the literature. *Ann Vasc Surg.* 2006;20:120–129.
- 34. Micallef M, Torreggiani WC, Hurley M, Dinsmore WW, Hogan B. The ultrasound investigation of scrotal swelling. *Int J STD AIDS*. 2000;11:297–302.
- 35. Collings C, Cronan JJ, Grusmark J. Diffuse echoes within a simple hydrocele: an imaging caveat. *J Ultrasound Med.* 1994;13:439–442.
- 36. Gooding GA, Leonhardt WC, Marshall G, Seltzer MA, Presti JC., Jr Cholesterol crystals in hydroceles: sonographic detection and possible significance. *AJR Am J Roentgenol*. 1997;169:527–529.