2014

www.jmscr.igmpublication.org

Impact Factor 3.79 ISSN (e)-2347-176x



Lipoma Like Liposarcoma

Authors

Dr. Pragnya Chigurupati, Dr. Manuneethimaran Thiyagarajan, Dr. Rubina Singh, Dr. Shalinee Rao, Prof. A.Vikram

Corresponding Author **Dr.Pragnya Chigurupati** Final year PG, Department- General surgery Sri Ramachandra University, Chennai Email- *pragnyac89@gmail.com*

INTRODUCTION

Soft tissue sarcomas are rare, unusual neoplasms accounting for <1% adult human cancers. They occur frequently in the extremity, followed by the trunk, retro peritoneum, head and neck respectively.

Most Retroperitoneal tumors malignant and one third are soft tissue sarcomas.

Amongst these, liposarcomas, malignant fibrous histiocytomas, leimyosarcomas are common.

Here, we are discussing a case report of our patient who presented with a retroperitoneal liposarcoma weighing 5 kgs.

CASE PRESENTATION

54 year old female patient presented with chief complaints of abdominal distension for 20 days. She had no other associated complaints. On examination, there was a vague mass extending from the suprapubic region to the epigastrium which did not move on respiration. Per rectal and per vaginal examinations were normal.

INVESTIGATIONS

Blood investigations were found to be within normal limits.

USG abdomen showed a fat attenuated lesion occupying the abdominopelvic region.

CECT whole abdomen showed- A large heterogeneous fat density mass (32x22x16cm), occupying almost the entire abdomen, displacing the adjacent bowel loops peripherally, displacing the kidneys and pancreas posteriorly. No areas of calcification/ encasement of infiltration of vessels or nerves seen within.

F/S/O Retroperitoneal liposarcoma.

JMSCR Volume||2||Issue||12||Page 3272-3276||December-2014

2014

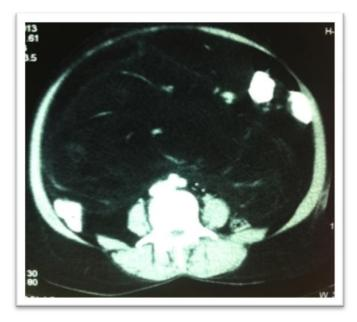

Fig -1 Axial view of the tumor occupying the entire abdomen

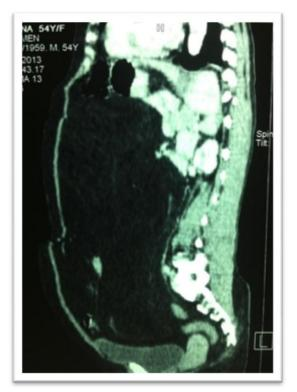

Fig -2 Sagittal view of the tumor occupying the entire abdomen.

TREATMENT

We planned on an exploratory laparotomy for the patient. DJ stenting was done. Following which, under general anesthesia, via a midline scar, the abdomen was opened. Intra operatively, a 50x30x15cm mass, arising from the retroperitoneum, from the root of the mesentry, displacing the bowel anteriorly, posteriorly and left laterally. The mass was not infiltrating any surrounding structures. Ligating the feeding vessels, we excised the mass. A drain was placed and abdomen was closed. The patient recovered well. Diet was started on pod 2, drain was removed on pod 4 and she was discharged on pod 7. DJ stents were removed after 2 weeks.

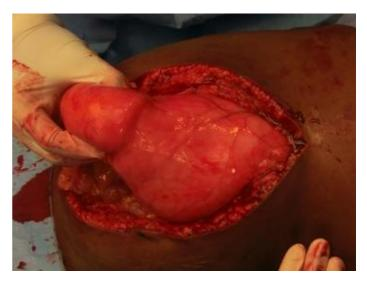

Fig 3-The Intra operative picture of the retroperitoneal tumour

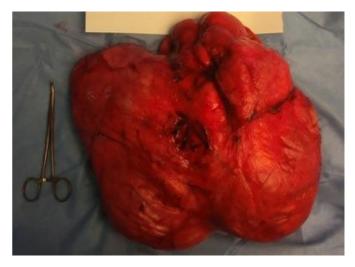

Fig -4 Liposarcoma- the excised specimen weighing 5 kgs

Dr. Pragnya Chigurupati et al JMSCR Volume 2 Issue 12 December 2014

2014

PATHOLOGY

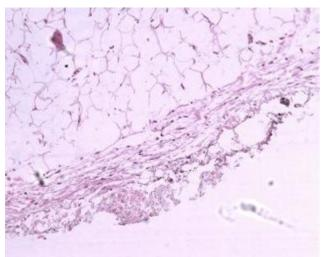

Fig -5 Histopathology -hematoxylin and eosin sections showing lobules of Mature adipocytes with a few cells resembling lipoblasts

Well differentiate dlipoma like Liposarcoma (retroperitoneum) pT2NxcMX-grade 1 Mitotic rate- <1 mitoses/10hpf Tumor necrosis- score 0

DISCUSSION

Retroperitoneal sarcomas are rare malignancies with an estimated incidence of 1000 cases per year in the United States. There are no anatomical compartments in the retroperitoneum, hence these neoplasms often grow to a large size and involve multiple adjacent structures before diagnosis.^[1] Liposarcoma comprises 41% of the retroperitoneal tumors and about 20% of them are >10cms at diagnosis.^[2]

Liposarcoma occurs most commonly in the extremities (52%), retroperitoneum (19%), and inguinal region (12%)^[3]. They are of mesodermal origin and they attain large sizes despite their poor

vascularization, weighing over 100 pounds. In literature, 18 and 42 kg liposarcomas have been recorded. ^[3]. They present with vague abdominal symptoms, weight loss , abdominal mass or obstructive symptoms.

Liposarcomas are subdivided into four well recognized subgroups based on morphology and cytogenic abnormalities: well differentiated, dedifferentiated, myxoid/round cell, and pleomorphic^[3]

CT and MRI are the imaging modalities of choice for retroperitoneal tumors. They define the extent of the tumor and invasion into the adjacent structures. In suspicion of a malignancy, staging can be done with a chest x ray or a ct thorax for lung metastases and an ultrasound abdomen. Careful consideration of cross sectional imaging and history is they key in determining whether a biopsy is indicated of not. If preoperative systemic therapy or radiotherapy is deemed to be potentially useful, then a biopsy maybe done. ^[12] For lesions that appear to be well differentiated retroperitoneal liposarcomas, as the sensitivity of CT is nearly 100%, there is virtually no role for preoperative biopsy. FNAC is indicated for recurrent tumors.

Primary management is the excision of the tumor with negative margins. In cases of infiltration, en bloc resection might include excision of the surrounding structures. The kidney is the most common structure to be excised. Laparoscopic surgery should be aggressively indicated in cases pre-operatively diagnosed as low-grade liposarcoma; however, the surgery should be meticulously indicated in cases of high-grade

JMSCR Volume||2||Issue||12||Page 3272-3276||December-2014

2014

neoplasms, like pleomorphic liposarcoma. Welldifferentiated, small, and well-capsulated retroperitoneal liposarcoma's are the best candidates for a laparoscopic approach. ^[8]

chemotherapy Neither nor radiotherapy arecurative^[13,14]. They have shown little efficacy in the treatment of retroperitoneal liposarcomas. There is no prospective randomized controlled trial confirming the potential benefit of radiotherapy that emerges from retrospective studies ^[11,15]. Adjuvant radiation is often not an option when given to large tumors due to the truncal location of retroperitoneal sarcomas and the doses required would be high. Adjuvant chemotherapy yields little benefit. In high-grade administration of adriamycin and disease. ifosfamide may yield partial responses in up to 50% of patients with increased overall survival; however, complete responses are seen in less than 10% of patients ^[7,11]

Locoregional recurrences remain the main cause of death in patients with retroperitoneal liposarcoma.^[9,10]. Excision/ Debulking still remains the treatment of choice for recurrences. [6,9,10]

From the literature, the overall 5-year survival for well-differentiated subtypes is 90%, while 5-year survival for pleomorphic subtypes is only 30-50%. De-differentiated and myxoid/round cell subtypes have intermediate 5-year survival rates of 75% and 60-90%, respectively. Well-differentiated liposarcomas may recur locally, but metastatic potential is low. Pleomorphic liposarcomas have high metastatic potential, accounting for the decreased rate of survival^[7]. Well differentiate dliposarcomas and myxoidliposarcomas have a good prognosis and their rates of metastasis are low compared to the other types of liposarcomas. [4,5]

Despite advances in medical care, the primary treatment of retroperitoneal liposarcomas is excision with negative margins. Post operative chemotherapy or radiotherapy depends on the surgical margin and the histopathology.

REFERENCES

- Operative Management of Primary Retroperitoneal Sarcomas: A Reappraisal of an Institutional Experience Hassan, Imran MD*; Park, Saung Z. MD*; Donohue, John H. MD*; Nagorney, David M. MD*; Kay, Paul A. MD, PhD†; Nasciemento, Antonio G. MD†; Schleck, Cathy D. BS‡; Ilstrup, Duane M. MS‡ February 2004 - Volume 239 - Issue 2 - pp 244-250
- Giant retroperitoneal liposarcoma Ángel Herrera-Gómez¹, César Ortega-Gutiérrez^{1*}, Alejandro Mohar Betancourt² and Kuauhyama Luna-Ortiz¹ World Journal of Surgical Oncology 2008, 6:115 doi:10.1186/1477-7819-6-115
- Giant Retroperitoneal Liposarcoma: A Case Report Chavan Shahaji,1Parasnis Amit,2 Punia Prashant,3 and Tekade Sachin3 Volume 2012 (2012), Article ID 869409, 2 pages http://dx.doi.org/10.1155/2012/869409
- 4. Giant retroperitoneal liposarcoma KATSUKI INOUE1,YOSHIO HIGAKI

JMSCR Volume||2||Issue||12||Page 3272-3276||December-2014

2014

AND HIDEKI YOSHIDA International Journal of Urology (2005) 12, 220–222

- Recurrence of Retroperitoneal Liposarcoma: Imaging Findings and Growth Rates at Follow-Up CT Eun Young Kim¹, Sung-Joo Kim², Dongil Choi¹, Soon Jin Lee¹, Seong Hyun Kim¹, Hyo K. Lim¹ and Sang Yong Song³ December 2008, Volume 191, Number 6
- Retroperitonealliposarcomas: the experience of a tertiary Asian center Ser Yee Lee^{12*}, Brian Kim Poh Goh¹, Melissa ChingChing Teo¹², Min Hoe Chew¹, Pierce Kah Hoe Chow¹²³, WaiKeong Wong¹²³, London LPJ Ooi¹²³ and KheeChee Soo¹²³
- 7. Laparoscopic Resection of a Retroperitoneal Liposarcoma: A Case Report and Review of the Literature RyoheiNomura ,HiromiTokumura, NaokiMatsumura Department of Surgery, Tohoku Rosai Hospital, Sendai, Japan
- Brennan MF. Chemotherapy for soft tissue sarcoma.SurgGynecolObstet 1986; 162:193-198
- Sato T, Yamaguchi T, Azekura K, et al. Repeated resection for intra-abdominal and retroperitoneal liposarcomas: long-

term experience in a single cancer center in Japan. IntSurg 2006; 91:267-271

- Raut CP, Pisters PW: Retroperitoneal sarcomas: Combined-modality treatment approaches. J SurgOncol 2006, 94(1):81-7.
- Current Diagnosis and Management of Retroperitoneal Sarcoma John E. Mullinax, MD, Jonathan S. Zager, MD, and Ricardo J. Gonzalez, MD
- 12. Ballo MT, Zagars GK, Pollock RE, et al.: Retroperitoneal soft tissue sarcoma: an analysis of radiation and surgical treatment. Int J RadiatOncolBiolPhys 2007, 67(1):158-63. PubMed Abstract | Publisher Full Text
- 13. Pawlik TM, Pisters PW, Mikula L, et al.: Long-term results of two prospective trials of preoperative external beam radiotherapy for localized intermediate- or high-grade retroperitoneal soft tissue sarcoma. Ann SurgOncol 2006, 13(4):508-17.
- 14. Pisters PW, Ballo MT, Fenstermacher MJ, et al.: Phase I trial of preoperative concurrent doxorubicin and radiation therapy, surgical resection, and intraoperative electron-beam radiation therapy for patients with localized retroperitoneal sarcoma. J ClinOncol 2003, 21(16):3092-7.